

EXHIBIT 1

**UNITED STATES DISTRICT COURT
SOUTHERN DISTRICT OF WEST VIRGINIA
AT CHARLESTON**

IN RE: ETHICON, INC., PELVIC REPAIR SYSTEM PRODUCTS LIABILITY LITIGATION THIS DOCUMENT RELATES TO WAVE 1 CASES	Master File No. 2:12-MD-02327 JOSEPH R. GOODWIN U.S. DISTRICT JUDGE
---	--

RULE 26 EXPERT REPORT OF DR. DANIEL ELLIOTT

Table of Contents

I.	Background and Qualifications	1
II.	Basis of Opinion.....	2
III.	Summary of Opinions	4
IV.	Expert Opinions.....	5
A.	Background on SUI and Treatments.....	5
1.	Normal Anatomy vs. Stress Urinary Incontinence	5
2.	Alternative/Traditional SUI Treatment Options	6
3.	Behavior Modification, Pelvic Floor Therapy and Exercises	6
4.	Medication	7
5.	Pessaries	7
6.	Surgery.....	8
7.	Marshall-Marchetti-Krantz and Burch Colposuspension	8
8.	Pubovaginal Slings (Autologous/Cadaveric)	8
B.	History of Synthetic Mesh Use in General Surgery	9
1.	Synthetic Mesh Use in Pelvic Floor	10
2.	Mentor ObTape®.....	10
3.	TVT – Retropubic	11
4.	TVT-Device and Prolene Mesh Sling	12
5.	TVT introducer	12
6.	TVT Rigid Catheter Guide	12
7.	Surgical Technique	13
C.	The Old Construction Heavy Weight/Small Pore Mechanically Cut Polypropylene Mesh in the TVT Should Not Be Used in the Pelvic Floor	13
1.	The mesh in the TVT is not inert and degrades.....	14
2.	The TVT mesh is Heavyweight and Small Pore causing increased tissue response, chronic inflammatory response, contraction and shrinkage of the mesh, fibrotic bridging and scar plate formation, and folding and curling of the mesh	18
3.	Ethicon’s cutting process made the mesh even more dangerous.....	23
4.	Ethicon’s Prolene Mesh tested positive for Cytotoxicity	27

5.	The TVT design is flawed because there is no way to properly tension the TVT device to lack of uniformity and it shrinks, ropes, curls and deforms making it too difficult to tension properly	30
6.	The MSDS for the Prolene mesh states not to use with strong oxidizers like peroxides which can be abundantly found in the vagina	32
D.	Ethicon Failed to Disclose and/or Downplayed Adverse Risks, Complications and Product Information in its Instructions for Use (“IFU”) for the TVT	34
E.	Ethicon Failed To Conduct Appropriate Studies Related to the TVT	37
F.	Ethicon Failed to Consider Numerous Known Risks and Hazards of the TVT in its Design Process	38
V.	Exhibits.....	39
VI.	Recent Testimony	39
VII.	Compensation	40

I. Background and Qualifications

I am an Associate Professor of Urology at Mayo Graduate School of Medicine in Rochester, Minnesota. I received an M.D. in 1993 from Loma Linda University School of Medicine in Loma Linda, California. Following graduation from medical school, I completed my surgical residency in Urology at the Mayo Graduate School of Medicine at the Mayo Clinic in 1999. I then completed a one-year advanced surgical fellowship at Baylor College of Medicine in Houston, Texas, in Neurourology, Urodynamics and Voiding Dysfunction. I then re-joined the faculty at the Mayo Clinic, where I have spent the last 15 years specializing in treating pelvic organ prolapse and urinary incontinence in women and urinary incontinence in men. I have published over 60 peer-reviewed articles and given over a hundred lectures, many of which relate to urinary incontinence and pelvic organ prolapse. A Mayo Clinic colleague and I were the first to perform robotic sacrocolpopexy surgery for the treatment of high-grade prolapse and to publish extensively on the subject. I am a frequent invited lecturer at medical and surgical conferences addressing pelvic organ prolapse and stress urinary incontinence and their evaluation, treatments, surgical options and management of complications. I have taken and passed the subspecialty credentialing process recently established by the combined boards of the American Board of Urology and American Board of Obstetrics and Gynecology in Female Pelvic Medicine and Reconstructive Surgery.

Attached, as Exhibit “A”, to this report is a copy of my current curriculum vitae, which includes an up-to-date list of my publications, presentations, awards, and other academic activities.

II. Basis of Opinion

I have been asked to provide opinions regarding the subject of female stress urinary incontinence, its evaluation, treatments, surgical options and management of complications as well as to address the actions of Ethicon, Inc., Ethicon Women's Health and Urology, a Division of Ethicon, Inc., Gynecare and Johnson & Johnson (collectively referred to as Ethicon). The focus of my investigation for this report is on the Tension-Free Vaginal Tape-Retropubic ("TVT") and, specifically, the characteristics of the product that make it defective or, in other words, that make the risks to the patient outweigh the benefits to the patients. My opinions are based on my personal knowledge, experience, and my investigation in this case. All of my opinions, and the basis of those opinions, are true and correct to the best of my knowledge and belief, including those related to scientific and medical issues, which I believe are true and correct to a reasonable degree of scientific and medical certainty. I do, however, reserve the right to supplement this report and my opinions in light of any additional material or information provided to me, including any reports submitted and/or any other discovery that is taken in this case. Furthermore, if called to testify, I would plan to use various demonstrative exhibits, animations, video recordings, and/or anatomic models to show the relevant anatomy and surgical procedures and to describe my opinions as set forth in this report.

My opinions and conclusions regarding the Tension-Free Vaginal Tape product, its surgical procedure, its impact on patients and surgical colleagues, as covered throughout this report, have not been derived in isolation or are the basis of solitary data and opinion; rather, my report has been formed and influenced by multiple sources, briefly summarized as follows. My independent clinical and laboratory mesh-specific research including clinical manuscripts pertaining to female SUI, female pelvic organ prolapse, including mesh-specific complications;

animal laboratory studies regarding the effects of polypropylene mesh and host foreign body response and inflammatory response; by advanced surgical fellowship training in Voiding Dysfunction and Neurourology, which is above and beyond the normal six-year urologic surgical training and my personal surgical, clinical, and research experience implanting synthetic mesh slings; my personal surgical, clinical, and research experience as a Female Pelvic Medicine and Reconstructive surgical specialist at a high volume tertiary center managing highly complicated SUI patients and the management of mesh-related complications, including the medical and surgical revisions, removal and treatment of synthetic mesh slings complications, including complications caused by the Ethicon TVT device; my attendance and participation at national and international Urological and Gynecological surgical meetings, including, but not limited to the International Pelvic Pain Society, International Continence Society meeting, Society of Female Urology and Urodynamics meeting, American Urologic Association meeting, Canadian Urological Association meeting, UCLA State of the Art Urology meeting, European Urological Association Subsection of Female Urology and Reconstructive Urology have also helped to form my opinions. I have prepared and have given lectures specifically focused on the complexities of treating female SUI and the management of complications associated with such treatments at national and international lectures including, but not limited to the International Continence Society meeting, Society of Female Urology and Urodynamics meeting, American Urologic Association meeting, Canadian Urological Association meeting, UCLA State of the Art Urology meeting, European Urological Association Subsection of Female Urology and Reconstructive Urology. I have had personal interactions and discussion with national and international urologic, gynecologic, urogynecologic and general surgery colleagues regarding the management of SUI in women, manifestation of mesh-specific complications and the treatment of mesh-

specific complications. As part of my interest in being as educated and as up-to-date and accurate as possible, I have reviewed the readily available medical literature pertaining to the treatment of SUI and the management of its complications from sources including but not limited to medical journals and the United States National Library of Medicine and the National Institute of Health.

I am a surgical journal editor and/or reviewer for 15 urologic and/or gynecologic journals (please see Curriculum Vitae for complete listing of journals) and was named Best Reviewer in Female Urology/Incontinence/Neurourology for two consecutive years (2012-2013) for the Journal of Urology. This is the highest honor awarded by the Editor of the Journal of Urology for excellence in manuscript review and preparation.

I have also performed a systematic review of internal Ethicon documents as they pertain to surgical mesh, TVT, the TVT procedure, expected SUI surgical results, expected SUI complications and rates of SUI complications, and marketing strategies designed for my surgical colleagues in urology, gynecology and urogynecology as well as for potential SUI patients. I have also reviewed the testimony of Ethicon employees. The materials I have reviewed and relied upon to form my opinion for this report are contained throughout the report and attached as Exhibit "B".

III. Summary of Opinions

- A. Background on SUI and Treatments
- B. History of Synthetic Mesh Use in Surgery
- C. The Polypropylene Mesh in the TVT Should Not Be Used in the Pelvic Floor
 - 1. Polypropylene mesh in the TVT is not inert and degrades
 - 2. The TVT mesh is Heavyweight and Small Pore causing increased tissue response, chronic inflammatory response, contraction of the mesh, fibrotic bridging, folding and curling of the mesh, and scar plate formation
 - 3. Ethicon's cutting process made the mesh even more dangerous

4. The TVT mesh tested positive for cytotoxicity which can cause cell death and complications to women and, therefore, it should not be used in the pelvic floor
 5. The TVT design is flawed because it is too difficult to properly tension the TVT device due to lack of uniformity, and the device shrinks, ropes, curls and deforms making it impossible to tension
- D. Ethicon Failed to Disclose and/or Downplayed Adverse Risks, Complications and Product Information in its Instructions for Use (“IFU”)
- E. Ethicon Failed to Test or Conduct Appropriate Studies Related to the TVT
- F. Ethicon Failed to consider numerous known risks and hazards of the TVT while designing the product.

IV. Expert Opinions

A. Background on SUI and Treatments

1. Normal Anatomy vs. Stress Urinary Incontinence

Female stress urinary incontinence (“SUI”), also known as intrinsic sphincter deficiency (ISD), is a relatively common condition in which a woman leaks urine when her body experiences an increase in abdominal pressure, which in turn increases the pressure on the bladder. The abdominal pressure (A.K.A. “stress”) is caused by a wide variety of activities including coughing, laughing, sneezing, jumping, bending over, picking something up, running, or any other sudden movement that increases pressure on the bladder.

In a woman, the urine leakage caused by SUI is due to factors like to weakening of the muscles that surround the urethra and/or a lack of fascial support for the urethra. The fascia below the urethra serves as a backboard to prevent the urethra from “falling down and funneling open.” SUI is much more common in women than in men, largely because of pregnancy, childbirth, menopause and hysterectomies, to mention a few. Each of these conditions cause physical changes in the fascia used to support the urethra, which in turn results or contributes to SUI. There are multiple fascias, or tissues, that support the urethra, including fascia located in

the area of the pelvic floor and endopelvic fascia. In a woman with SUI, these fascia fail to provide sufficient support for the urethra, allowing the urethra to move downward when there is a sudden increase in pressure, such as that caused by a cough or a sneeze. When this happens, urine leaks out of the urethra.

SUI can have very serious effects on a woman's physical and mental health. It is not uncommon for women with SUI to stop participating in activities they once enjoyed, such as sports and other recreational activities or experience mental illness such as depression.

2. Alternative/Traditional SUI Treatment Options

Stress urinary incontinence affects approximately 15% to 35% of women in population-based studies [Abrams et al]. While surgical treatments are generally safe and highly effective, women with stress incontinence symptoms may wish to avoid or defer surgery for medical or personal reasons. Further, expert consensus groups recommend that non-surgical options should be offered as first-line therapy for incontinence [Hays et al].

3. Behavior Modification, Pelvic Floor Therapy and Exercises

Simple lifestyle or behavioral modifications such as weight loss and/or avoidance of dietary irritants such as caffeine and nicotine are often the first line of treatment and therapy and may be the only treatment necessary. Also, pelvic floor muscle exercises (Kegel exercises) are used to strengthen the muscles surrounding the urethra so that urine is less likely to leak. These therapies require time, effort and commitment, but they do not have side effects and are often very effective.

Alternatively, pelvic floor electrical stimulation utilizes electrical current to strengthen the pelvic floor and to improve its function. Biofeedback is a treatment regimen performed under the care of a specialist and/or physical therapist. It is a safe and effective method of increasing pelvic floor strength and has a role in helping women with mild stress incontinence.

Biofeedback attempts to retrain patients on how to more appropriately use their pelvic floor muscles thereby improving their urine control. Consequently, the patient becomes more aware of her pelvic muscles and will be better able to identify and use them. Pelvic floor electrical stimulation combined with biofeedback may prove useful in that the electrical stimulation provides a passive contraction with increased awareness, via biofeedback, of pelvic muscle contractions.

4. Medication

There are several medications that have been studied for the potential treatment for SUI (Topical Estrogen, α -Adrenergic Agonists, Imipramine, Duloxetine, β -Adrenergic Antagonists, and β -Adrenergic Agonists). However, to date their benefit is minimal for SUI and is essentially limited to possibly benefiting overactive bladder.

5. Pessaries

Pessaries have been used for thousands of years to treat pelvic organ prolapse and SUI and, prior to the advent of successful surgical options; pessaries were essentially the only viable treatment for POP and SUI. Specifically, “continence pessaries” represent an alternative or complementary non-surgical approach to the treatment of stress incontinence. These devices work by providing a platform against which the urethra can compress during strenuous activity such as lifting or coughing. There are several studies describing the effectiveness of pessaries for treatment of stress incontinence but most of these studies are based on small samples of participants with short-term follow-up, which make their results questionable. Ultimately, however, due to inherent limitations of effectiveness and complications such as vaginal pain, discharge, odor and necessity of routine medical care, most patients with SUI using pessaries discontinue using the pessary.

6. Surgery

Surgeons have spent hundreds of years trying to develop successful treatments for SUI. Over the course of time, several successful surgical techniques have been devised, but all of the treatments have the common component of reestablishing support for the urethra that has been weakened and damaged by childbirth, hysterectomy, obesity and age.

7. Marshall-Marchetti-Krantz and Burch Colposuspension

In the 1940s, the Marshall-Marchetti-Krantz (MMK) procedure was developed. The MMK procedure is a surgery in which the surgeon secures the neck of the bladder—i.e., where the bladder meets the urethra—to the pubic bone with a series of sutures. The Burch colposuspension procedure is another procedure that was developed shortly after the MMK procedure. The Burch procedure is successful in treating urinary incontinence with success rates equivalent to mid-urethral synthetic slings. The Burch procedure takes longer than a procedure to implant a synthetic mid-urethral sling, however, the long-term complications with Burch related to chronic pain and dyspareunia are minimal when compare to mid-urethral synthetic slings.

8. Pubovaginal Slings (Autologous/Cadaveric)

In the 1980s, a major advancement occurred with the introduction of a procedure known as the pubovaginal sling (PVS). The procedure uses harvested tissue from the tough abdominal wall tissue called abdominal fascia and then implants that tissue in the shape of a sling (hammock) around the neck of the bladder and up to the abdominal wall. Since the fascial tissue comes from the patient herself it is called “autologous” meaning tissue that comes from the same individual. The procedure rapidly rivaled the Burch colposuspension as the “gold standard” for the treatment of SUI in women. With the advent of biologic and synthetic mesh-slings the number of PVS procedures initially decreased. However, with the increasing awareness among surgeons and

patients regarding the complications (dyspareunia, life-altering pain, chronic sexual dysfunction, erosions and the others listed throughout this report) of vaginal synthetic mesh use, the PVS procedure has seen a significant resurgence. In some regions and practices around the nation, the PVS has become the mainstay of therapy. In my own personal practice, at a major tertiary referral medical center, I have abandoned essentially all synthetic mesh sling implantation due to the problems associated with complications, patients' fears, patients' refusal to have mesh inserted into their bodies and cost.¹

B. History of Synthetic Mesh Use in General Surgery

Abdominal and thoracic wall weaknesses, called hernias, exist due to weaknesses within the abdominal wall or thoracic wall due to conditions such as birth defects, surgery, and radiation effects. Traditional hernia repair surgery evolved using sutures (stitches) to bring the native tissue together. However, due to the inherent weaknesses of the tissues, failure was common and frequently resulted in significant pain and suffering for the patient. Therefore, in the 1950s, surgical meshes for hernia repairs were introduced. Subsequently, academic presentations, surgical reports and journal manuscripts began to describe mesh-related complications such as chronic pain, abdominal wall rigidity, mesh contraction, infection, fistula formation, chronic inflammatory process and recurrence.

An abundant amount of evidence in the medical literature and basic science data has been gathered over the past two decades that indicate that there is a strong and direct relationship between postoperative mesh complications and mesh design. Reducing mesh-related complications demands a thorough understanding and knowledge of the chemical, physical and synthetic characteristics of meshes and how they react inside the human body. Based upon vast amounts of general surgery and basic science literature, there is a consensus that synthetic

meshes that are low-weight, large-pore size, high porosity, monofilament, and capable of maintaining their elasticity under load will have the better results with fewer complications. Of all the mesh characteristics, mesh stiffness, porosity and the pore size of the mesh are of critical importance.

1. Synthetic Mesh Use in Pelvic Floor

Introduced in April 1997 as a treatment for female urinary stress incontinence, the ProteGen® sling was a synthetic polymer (polyester) mesh sling implant not a polypropylene mesh as is TVT. Surgeons implanted the ProteGen polyester sling underneath the urethra to provide support and to reduce SUI. Unfortunately, nearly immediately following Protogen's launch, a large number of patients began experiencing severe complications such as polyester mesh erosion through the vaginal wall, vaginal infections, vaginal discharge, vaginal bleeding, foul odor and dyspareunia. In January 1999, Boston Scientific Corporation, ProteGen's manufacturer, recalled the product due to the unusually high number of complications. In the December 1999 edition of *The Journal of Urology*, a group of respected urologists from across the United States reported their findings on those complications. These findings included a high rate of complications such as tissue erosion and urethral erosion among patients in whom the ProteGen sling was placed.

During the TVT-Retropubic's FDA submission process in the late 1990s, Ethicon used the ProteGen® sling as its predicate device despite the problems and ultimate recall discussed above.

2. Mentor ObTape®

The ObTape® bladder sling was introduced in 2003 by the Mentor Corporation. The ObTape mesh sub-urethreal sling is a medical device, which was inserted through via a surgical procedure via the transobturator route for the treatment of female stress urinary incontinence.

ObTape bladder sling was used in around 36,000 women prior to its elimination from the medical device market in 2006 due to its high rate of complications. Although the Ob Tape mesh was presented as a permanent solution, a large number of women have experienced debilitating complications associated with their ObTape treatment. A 2007 study showed that over 20% of ObTape recipients experienced the extrusion of the sling through the vaginal walls [Siegal et al]. Other patients developed vaginal discharge, as well as pain during sexual intercourse as well as pelvic abscesses. Originally, it was assumed that problems with the ObTape sling stemmed from the mistakes of doctors. However, subsequent findings showed that the ObTape sling had an inherent design defect due to its use of overly dense and non-woven sling material. ObTape mesh erosions into the urethra can also result in the excretion of blood and urine. Initially, mesh erosion is typically treated with a cream prescribed by a doctor; but in many cases, the cream will not fix the mesh complication. In many mesh erosion instances, further surgery may be required to remove the mesh implant. Removal of the ObTape mesh sling may be successful in treating mesh erosion, but in some situations, even after multiple surgeries, there may be persisting complications due to mesh erosion.

3. TVT – Retropubic

The Gynecare TVT device is intended to be used as a pubovaginal suburethral sling for treatment of female stress urinary incontinence (SUI), caused by from urethral hypermobility and/or intrinsic sphincter deficiency. Gynecare TVT introducer, rigid catheter guide and Gynecare TVT abdominal guides and couplers are available separately and intended to facilitate the placement of the Gynecare TVT device. The reusable TVT handle and rigid catheter guide are also used to facilitate device placement.

The components to the TVT-Retropubic procedure are the TVT device, the polypropylene mesh sling attached to needles, TVT Introducer and the TVT Rigid Catheter Guide.

4. TVT-Device and Prolene Mesh Sling

The TVT device is a sterile single-use device consisting of one piece of undyed Prolene® polypropylene mesh (tape) approximately 1/2 x 16 inches (1.1 x 40 centimeters), covered by a plastic sheath cut in the middle, and held between two stainless steel needles bonded to the mesh and sheath with plastic collars. The Prolene mesh is constructed of knitted filaments of extruded polypropylene strands identical in composition to that used in Prolene polypropylene nonabsorbable surgical suture. The mesh is approximately 0.027 inches (0.7 millimeters) thick. This material “when used as a suture” has been reported to be “non-reactive and to retain its strength indefinitely” in clinical use. According to the Ethicon IFU, the Prolene mesh is knitted by a process “which interlinks each fiber junction and which provides for elasticity in both directions. This bi-directional elastic property allows adaptation to various stresses encountered in the body.”¹

5. TVT introducer

The TVT introducer is a non-sterile and reusable surgical tool for the TVT-Retropubic procedure. The introducer is constructed of stainless steel. It consists of three parts; a handle, an inserted threaded metal shaft and a synthetic rubber O-ring. The rubber O-ring prevents the shaft from falling out from the handle when the introducer is held upside down during surgical use. The introducer is intended to facilitate the passage of the TVT device from the vagina to the abdominal skin. It is connected and fixed to the needle, via the threaded end of the shaft, prior to inserting the needle with the tape.

6. TVT Rigid Catheter Guide

The TVT Rigid Catheter Guide is a non-sterile, reusable instrument intended to facilitate

¹ ETH.MESH.00353639, ETH.MESH.00015699 –00015706; ETH.MESH.00013506; ETH.MESH.00922443-00922445; ETH-00938; Walji Deposition p471-472; Robinson Deposition 3-14, p683-684; Kirkemo Deposition 4-18, p246-247, Ciarrocca Deposition 3-29, p264

the identification of the urethra and the bladder neck during the surgical procedure. It is inserted into a Foley urinary catheter.

7. Surgical Technique

A small anterior vaginal wall incision with lateral dissection is made under the midurethra as well as two suprapubic skin incisions. After the introducer is attached to the end of one of the needles, the device is passed paraurethrally penetrating the urogenital diaphragm passing closely behind the pubic bone up to the abdominal incision. Insertion and passage are controlled by using one finger in the vagina under the vaginal incision and fingertip control on the pelvic rim. Via use of a Foley catheter and the rigid catheter guide, the urethra and empty bladder are moved contralateral to the side of the needle passage. The procedure is then repeated on the other side. After passage of the needles, cystoscopy is performed to confirm bladder integrity. The needles are pulled upward to bring the tape (sling) loosely (i.e., without tension) under the midurethra. The needles are then separated by cutting from the tape. The plastic sheaths that surround the tape are removed. By using patient feedback (e.g., coughing with a full bladder), appropriate tension on the sling is supposed to be determined taking care to avoid over-tensioning. During this test, the vaginal incision should temporarily be closed by a gentle grip with a small forceps. Following this procedure, catheterization is not typically required.

C. The Old Construction Heavy Weight/Small Pore Mechanically Cut Polypropylene Mesh in the TVT Should Not Be Used in the Pelvic Floor

Because of the defective characteristics of the TVT discussed below and throughout this report, Ethicon fell below the standard of care of a reasonable and prudent medical device manufacturer. The old construction mechanically cut and laser cut mesh used in the TVT device should not be used in the pelvic floor because the risks of the device far outweigh the benefits of the device. The inadequacies of the mesh and the TVT lead to long term complications,

including but not limited to, pain, acute and chronic pelvic pain, vaginal pain, permanent dyspareunia, injury and pain to partner during sexual intercourse, negative impact on sexual function, the risk of multiple pelvic erosions that can occur throughout one's lifetime, vaginal scarring, vagina anatomic distortion, inability to remove the device, permanent risks for erosions, the need for multiple surgical interventions that carry with them significant risks of morbidity, the development of worsening incontinence and urinary dysfunction including urinary urgency, urinary urge incontinence, urinary retention, suprapubic pain, suprapubic numbness, pain with lifting, pain with ambulation, and pain with sitting.

1. The mesh in the TVT is not inert and degrades

As polypropylene has been used in surgery for over 50 years as a suture material, Ethicon marketed the mesh in TVT as inert. However, many published studies and internal Ethicon studies and documents show that the mesh is not inert and does degrade.² In 1987, Ethicon tested samples of explanted Prolene mesh made from the same material as the TVT mesh.³ After 8 years of implantation, the testing showed that the mesh was severely cracked. In 1992, Ethicon completed a study where Prolene sutures were implanted in beagle dogs for up to seven years. These sutures were removed from the dogs and examined by Ethicon's own scientists, who

² ETH.MESH.08315783 2012 + M CER: Reduction of the mass [of the implant] and the increase in the pore size of the mesh implant foreign body are seen to alter the inflammatory response which in turn is likely to alter tissue ingrowth... As the mass of the mesh implant is reduced and the pore size is increased the surface area exposed to the host is reduced, and the foreign body reaction to the implant is reduced.”; ETH.MESH.02589033 - 02589079; ETH-80645 – 80651; Robinson Deposition 3-13, p 120; Hinoul Deposition 4-5, p165-170; Robinson Deposition 3-13, p129-130; Kirkemo Deposition 4-18, p138; 84 Klinge U, Klosterhalfen B, Muller M et al: Foreign body reaction to meshes used for the repair of abdominal wall hernias. Eur J Surg. 1999 Jul;165(7):665-73. Klinge U, Klosterhalfen B, Birkenhauer V: Impact of polymer pore size on the interface scar formation in a rat model. J. Surgical Research 103, 208-214 (2002). Klinge U, Klosterhalfen M, Muller A et al: Shrinking of polypropylene mesh in vivo: an experiment study in dogs. European Journal of Surgery Volume 164, Issue 12, pages 965–969, December 1998.; Klosterhalfen B, Klinge W, Schumpelick V: Functional and morphological evaluation of different polypropylene-mesh modifications for abdominal wall repair. Biomaterials. 1998 Dec;19(24):2235-46.; Klosterhalfen B, Klinge W, Hermanns B et al: Pathology of traditional surgical nets for hernia repair after long-term implantation in humans. [ABSTRACT] Chirugr 2000;71:43-51.; Klosterhalfen B, Junge K, Klinge W. The lightweight and large porous mesh concepts for hernia repair. Expert Rev Med Devices. 2005 Jan;2(1):103-17. Clave A, Yahi H, Hammou J, et al. Polypropylene as a reinforcement in pelvic surgery is not inert: comparative analysis of 100 patients. Int Urogynecol J. 2010 Mar;21(3):261-70. Klinge et al The Ideal Mesh Klosterhalfen et al: Retrieval study at 623 human mesh explants made of polypropylene. Kwon Inflammatory Myofibroblastic tumor Birolini Mesh Cancer Sternschuss Post implantation alteration of polypropylene in humans ETH.MESH.02091873 -- abnormal chronic toxicity and doing nothing

³ ETH.MESH.12831407

found surface degradation in many of the samples after 7 years of implantation.⁴ Ethicon scientist and corporate spokesperson, Thomas Barbolt, agreed that surface degradation can occur with the TVT mesh, and that this fact was confirmed by the Ethicon studies.⁵

Further evidence that polypropylene mesh degrades over time was provided in 1998 by the publication of the Mary article, who studied the phenomenon of mesh degradation, and concluded the process of polypropylene cooling, where the polypropylene strand cools first on the inside and then on the outside can make the strand more susceptible to degradation on the outside.⁶ In 2007, Costello et al., reported that polypropylene is more susceptible to degradation due to oxidation caused by inflammatory response. Using Scanning Electron Microscopy (SEM), degradation could be seen in polypropylene in the form of cracks and peeling.

Dr. Donald Ostergard, urogynecologist and founder of AUGS, created a presentation titled “Polypropylene is Not Inert in the Human Body” in which he described degradation of in vivo polypropylene.⁷ Dr. Ostergard concluded that Prolene mesh degradation occurs by oxidation. He further concluded that a large surface area, such a piece of surgical mesh, in contrast to a suture, incites more inflammation and results in more oxidation since more macrophages are present. These macrophages then secrete hydrogen peroxide and hypochlorous acid to oxidize the mesh, which can cause the mesh to become brittle and to crack. As discussed below, these changes cause complications to patients due to the increased inflammatory response.

In a 2010 article by Clave et al., 100 explants were analyzed. Results showed a greater than 20% rate of degradation from the implants. They concluded that “for transvaginal surgery, clinical experience indicates the use of low density, large pore implants knitted from a

⁴ ETH.MESH.05453719

⁵ Deposition of Thomas Barbolt, January 8, 2014, pg 409:2-13; 516:21-517:4

⁶ Mary, Celine, et. al. Comparison of In Vivo Behavior of Polyvinylidene Fluoride and Polypropylene Sutures used in Vascular Surgery

⁷ “Polypropylene is Not Inert in the Human Body” Presentation by Donald R. Ostergard

monofilament to facilitate tissue integration, and decrease the inflammatory response....not all types of PP implants degraded equally.” It should be noted that the lead author, Henri Clave, holds an educational position for Ethicon Europe. In fact, Ethicon’s scientists responded to that article, admitting that it was possible that the polymers may be subject to surface degradation free radicles and oxygen species in the human body, but that it did not know the clinical significance of these reactions.⁸ Later, in 2013, the Wood study showed that polypropylene explanted from a patient showed significant oxidation of the material, and concluded that polypropylene will degrade in an oxidizing environment, such as a foreign body response in the human body.⁹ Other authors and studies have demonstrated similar results with polypropylene in general.¹⁰ In 2015, seven explants from sling devices including the TVT, were removed 4-7 years after implantation. Comparison of SEM images for explant samples with control pristine samples revealed extensive surface degradation and the formation of surface cracks in the samples, demonstrating the polypropylene fibers from mid-urethral slings are not inert over time.¹¹

As polypropylene degrades, the inflammatory response increases and intensifies. The abraded fiber surface increases the surface area of the mesh, provides multiple areas that can effectively harbor bacteria, become brittle and creates a “barbed-wire” effect, all of which lead to

⁸ ETH.MESH.07205369

⁹ Wood, et. al. Materials characterization and histological analysis of explanted polypropylene, PTFE, and PET hernia meshes from an individual patient. *J Mater Sci*: 24:1113-1122 (2013).

¹⁰ Iakovlev, et al., Pathology of Explanted Transvaginal Meshes. *Intl . Science Index Vol. 8 No. 9* (2014); Martin, MK Gupta, JM Page, F Yu, JM Davidson, SA Guelcher, CL Duvall. Synthesis of a Porous, Biocompatible Tissue Engineering Scaffold Selectively Degraded by Cell-Generated Reactive Oxygen Species. *Biomaterials* 35(12):3766-76, 2014; AE Hafeman, KJ Zienkiewicz, AL Zachman, HJ Sung, LB Nanney, JM Davidson, SA Guelcher. Characterization of degradation mechanisms of biodegradable lysine-derived aliphatic polyurethanes. *Biomaterials* 32(2):419-29, 2011.

¹¹ Tzartzeva, et al. In-depth nano-investigation of vaginal mesh and tape fiber explants in women. Abstract 366 (2015);

an increased risk of an enhanced and chronic inflammatory response, as well as chronic infections due to bacterial proliferation at the mesh surface.¹²

The literature and internal Ethicon studies demonstrate that Ethicon's surgical polypropylene meshes oxidize, degrade, crack and peel in human tissue and become brittle. Dr. Iakovlev has also published numerous articles showing and explaining the degradation and surface cracking of polypropylene explants using histological and transmission electron microscopy approaches.¹³

Ethicon also knew this information before and at the time of launch of the TVT. There are Ethicon studies dating back as far as 1983 using test methods nearly identical to Dr. Iakovlev's showing in vivo degradation of the Prolene polypropylene material.¹⁴ Ethicon conducted additional studies in 1985 (dog study) and in 1987 (human explants); both showing in vivo degradation and cracking of the polypropylene materials.¹⁵ In fact, Ethicon had its meshes reviewed by an outside consulting company who found that its meshes degrade and that the process starts immediately.¹⁶ Yet, Ethicon never performed a study to determine the clinical significance of the degradation of its mesh.

It is my opinion, to a reasonable degree of medical and scientific certainty that polypropylene degrades in the human body causing the complications discussed throughout this report to women.

¹² [Mamy L, Letouzey V, Lavigne J et al: Correlation between shrinkage and infection of implanted synthetic meshes using an animal model of mesh infection. *Int Urogynecol J*. 2011 Jan;22(1):47-52.]

¹³ Iakovlev V, Guelcher S, Bendavid R. In Vivo Degradation of Surgical Polypropylene Meshes: A Finding Overlooked for Decades. *Virchows Archiv* 2014, 463(1): 35; Iakovlev V, Guelcher S, Bendavid R. In Vivo Degradation of Surgical Polypropylene Meshes: A Finding Overlooked for Decades. *Virchows Archiv* 2014, 463(1):35.

¹⁴ ETH.MESH.15955438

¹⁵ ETH.MESH.00004755; ETH.MESH.11336474; ETH.MESH.13334286

¹⁶ ETH.MESH.07192929

2. The TVT mesh is Heavyweight and Small Pore causing increased tissue response, chronic inflammatory response, contraction and shrinkage of the mesh, fibrotic bridging and scar plate formation, and folding and curling of the mesh

Ethicon scientists have known for over 16 years that heavyweight, small pore meshes are associated with excessive foreign body reaction, chronic inflammation, bridging fibrosis, scar plate formation, and consequential shrinkage of the mesh.¹⁷ Further, Ethicon knew that the TVT mesh is heavyweight and has small pores.¹⁸ Ethicon has realized the need for decreasing complications rates from its heavyweight, small pore meshes through the development of lighter weight materials, which elicit a lower inflammatory response in the human body.¹⁹ In fact, Ethicon has developed lighter weigh materials for use elsewhere in the human body, including the pelvic floor. However, today, Ethicon continues to use the heavyweight, small pore Prolene mesh, originally developed in 1974 for use in hernia surgery, for its TVT device used for SUI.²⁰ This is true despite the fact that Ethicon knows the heavyweight, small-pore meshes have a greater inflammatory response and is related to increased rates of patient complications than lightweight large pore meshes regardless of where the mesh, is located in the human body.²¹

The implantation of the TVT mesh creates a foreign body reaction and a chronic inflammatory response that can lead to chronic pain in the patient. The body's foreign body response to the mesh can cause a severe and chronic inflammatory reaction leading to excessive scarring in and around the mesh and the degree of this reaction is directly related to the weight

¹⁷ ETH.MESH.05479411; Klinge U., Klosterhalfen B., Birkenhauer V., Junge K., Conze J., and Schumpelick V., Impact of Polymer Pore Size on the Interface Scar Formation in a Rat Model; Cobb W, Kercher K, Heniford T. The Argument for Lightweight Polypropylene Mesh in Hernia Repair. Surgical Innovation. 2005; 12(1):T1-T7; Cobb, W., et al. Textile Analysis of Heavy Weight, Mid-Weight, and Light Weight Polypropylene Mesh in a Porcine Ventral Hernia Model. Journal of Surgical Research 136, 1-7 (2006); Klinge U, Klosterhalfen B, Muller M, Ottinger A, Schumpelick V. Shrinking of Polypropylene Mesh in vivo: An Experimental Study in Dogs. Eur J Surg. 1998; 164; 965-969; Klosterhalfen, B., Junge, K., Klinge, U. The lightweight and large porous mesh concept for hernia repair. Expert Rev. Med. Devices. 2005; 2(1)

¹⁸ ETH.MESH.05479411, Cobb et. al., The Argument for Lightweight Polypropylene Mesh in Hernia Repair, Deposition of Joerg Holste, July 29, 2013 40:12-15, Deposition of Brigitte Hellhammer MD., September 11, 2013 151:16-20, ETH.MESH.05479535

¹⁹ ETH.MESH.01203957, Trial Testimony of Piet Hinoul, Batiste March 27, 2014 afternoon, 73:11-25

²⁰ ETH.MESH.04941016, HMESS_ETH_02030355,

²¹ Deposition of Joerg Holste, July 29, 2013 95:4-11

and pore size of the mesh device.^{22 23 24 25} Ethicon has known that clinical data have shown more chronic pain with heavyweight meshes such as the TVT mesh, than with lightweight, partially absorbable meshes. Ethicon's own medical director has stated that the presence of the foreign body, i.e. the TVT mesh, can be responsible for chronic pain syndrome in the patient.²⁶ In fact, one study has found that heavyweight meshes with small pores had to be explanted due to chronic pain more frequently than lightweight meshes with large pores.²⁷

The foreign body reaction caused by the TVT mesh is chronic and this chronic inflammation and reaction can lead to mesh contraction and shrinkage.²⁸ Most studies show less shrinkage than heavyweight meshes, and pore size is one of the most important factors regarding mesh shrinkage.²⁹ Ethicon knew that all polypropylene meshes experience a 20-50% reduction in their initial size following implantation in the body.³⁰ Ethicon's medical director knew that the TVT mesh can shrink, and generally believed the TVT mesh would shrink approximately 30% post implantation.³¹ The mesh contraction and shrinkage can increase the degree of foreign body reaction and mesh degradation, increasing the degree of pelvic pain and pelvic floor dysfunction such as sexual activity and urination, pain with sitting, and ambulation.³²

A recent study has shown that mesh shrinkage is progressive and there is a linear evolution of the contraction rate over time, indicating that mesh contraction continues in the

²² Deposition of Piet Hinoul, April 4, 2012 99:99-99:25

²³ ETH.MESH.08315782

²⁴ Trial Testimony Piet Hinoul, March 27, 2014 afternoon, 27:10-17

²⁵ ETH.MESH.05916450

²⁶ ETH.MESH.01202102

²⁷ Klosterhalfen, B, Junge, K, Klinge, U, "The lightweight and large porous mesh concept for hernia repair," Expert Rev. Med. Devices, 2005 2(1)

²⁸ Deposition of Christophe Vailhe June 21, 2013 838:8-19

²⁹ ETH.MESH.02316781

³⁰ Cobb W, Kercher K, Heniford T. The Argument for Lightweight Polypropylene Mesh in Hernia Repair. Surgical Innovation. 200

³¹ ETH.MESH.03910418

³² De Tayrac, et. al. Garcia M, Ruiz V, Godoy A, et al: Differences in polypropylene shrinkage depending on mesh position in an experimental study. American Journal of Surgery Vol 193, Issue 4, April 2007, p538-542

patient's body indefinitely into the future.³³ Vaginal mesh contraction can result in vaginal fibrosis, infection, chronic vaginal pain, chronic pelvic pain, vaginal shortening, vaginal narrowing, vaginal extrusion, adjacent organ erosion, and dyspareunia. Feiner and Maher evaluated 17 women with vaginal mesh contraction to demonstrate that the mesh caused the condition. The patients' presenting complaints included severe vaginal pain, dyspareunia, and focal tenderness over contracted portions of mesh on vaginal examination, mesh erosion, vaginal tightness, and vaginal shortening. The patients underwent surgical intervention with mobilization of mesh from underlying tissue, division of fixation arms of the central graft, and excision of contracted mesh. Fifteen of 17 (88%) patients reported a 'substantial reduction in vaginal pain following explantation, while none of 11 (64%) reported 'substantial' reduction in dyspareunia. However, despite Feiner's relative success with mesh explantation, the adverse effects of transvaginal mesh contraction caused permanent life-altering sequelae in 22-46% of patients in this study.³⁴ I personally see this type of permanent life-altering sequelae in my daily practice in patients I treat for severe complications related to mesh slings, including Ethicon's TVT device.

Polypropylene induces a rapid and acute inflammatory response and a strong scar formation. Heavyweight meshes with small pores such as the mesh in the TVT, induce an intense, chronic foreign body reaction with intensified bridging scar formation.³⁵ An increased foreign body reaction with a chronic inflammatory response and the forming of a rigid scar plate are the primary reasons for the shrinkage and contraction of meshes. Decreasing the weight of

³³ Mamy L, Letouzey V, Lavigne J et al: Correlation between shrinkage and infection of implanted synthetic meshes using an animal model of mesh infection. *Int Urogynecol J*. 2011 Jan;22(1):47-52;

³⁴ Feiner B, Maher C. Vaginal mesh contraction: definition, clinical presentation, and management. *Obstet Gynecol*. 2010 Feb;115(2 Pt 1):325-30.;

Foon R, Toozs-Hobson P, Latthe P. Adjuvant materials in anterior vaginal wall prolapse surgery: a systematic review of effectiveness and complications. *Int Urogynecol J Pelvic Floor Dysfunct*. 2008 Dec;19(12):1697-706.

³⁵ ETH.MESH.02316781

these meshes reduces both shrinkage and the inflammatory response. A pore size of greater than 1 mm is needed to prevent the fibrotic bridging and scar plate formation.³⁶ The mesh in the TVT has a pore size that is less than 1mm after implantation.³⁷ The fact that the pore size of the TVT is not greater than 1mm in all directions prevents proper tissue integration, which can reasonably be expected to result in the development of a rigid scar plate, leading to, among other things, the potential for increased erosion, pain, nerve entrapment, and dyspareunia.

Ethicon knew as early as 1998 that the construction and weight of the Prolene mesh utilized in the production of the TVT needed to be improved due to the fact that the mesh curled and folded under tension and would not return to its original shape, remaining curled.³⁸ Ethicon embarked on the “Prolene Mesh Improvement Project” to address these problems with the mesh. Ethicon ultimately changed the original, heavyweight 1974 mesh used for flat hernia repairs by (1) changing the construction of the mesh to prevent the mesh from curling up under tension, and (2) changing the size of the fiber used in the mesh from a 6 mil fiber to a 5 mil fiber, making the mesh lighter weight.³⁹ Despite these improvements to the Prolene flat hernia mesh, Ethicon continues to use the original construction, heavier weight 6 mil Prolene mesh in the TVT product. This is true even though Ethicon knows that mesh curls under tension, and that the mesh is known for its “bad curling quality.”⁴⁰ Even though the initial long-term intent of the mesh improvement project was to replace the TVT mesh with the improved construction,

³⁶ ETH.MESH.01785259; ETH.MESH.02316781; ETH.MESH.02148431 Klosterhalfen B, Junge K, Klinge W. The lightweight and large porous mesh concepts for hernia repair. Expert Rev Med Devices. 2005 Jan;2(1):103-17; Batke deposition 08/01/012 113:3 to 114:3, 172:6 to 174:15, 118:10 to 120:25; Hellhammer deposition 09/12/13 403:18 to 404:9; 407:13-23; Holste depositions 07/29/13 51:3 to 53:6; Holste Deposition 12/14/12 89:20 to 90:21; Semin Immunopathol (2011) 33:235-243 - a Scar net formation following large pore (~3 mm) and b scar plate formation following small-pore (~0.3 mm) mesh implantation; Arnaud deposition 9/25/13 756:9 to 757:8; ETH.MESH.03021946 T-Pro Stage Gate Meeting on August 25, 2008; ETH.MESH.02587926 When the Implant Worries the Body; ETH.MESH.01752532: Mesh Design Argumentation Issues; ETH.MESH.01785259 January 17, 2010 Email re; +M relaxation; ETH.MESH.04941016 Lightweight Mesh Development

³⁷ ETH.MESH.08315783;

³⁸ ETH.MESH.09264945

³⁹ ETH.MESH.10603246, HMESH_ETH_00782152

⁴⁰ ETH.MESH.02182839, HMESH_ETH_02030355

lightweight mesh,⁴¹ Ethicon did not use the improved material because it felt that the changed mesh would “obsolete the clinical data” they already had on the TVT product, which was a competitive advantage for the company.⁴² An illustration of the TVT Prolene mesh curling after being placed under tension can be seen below.

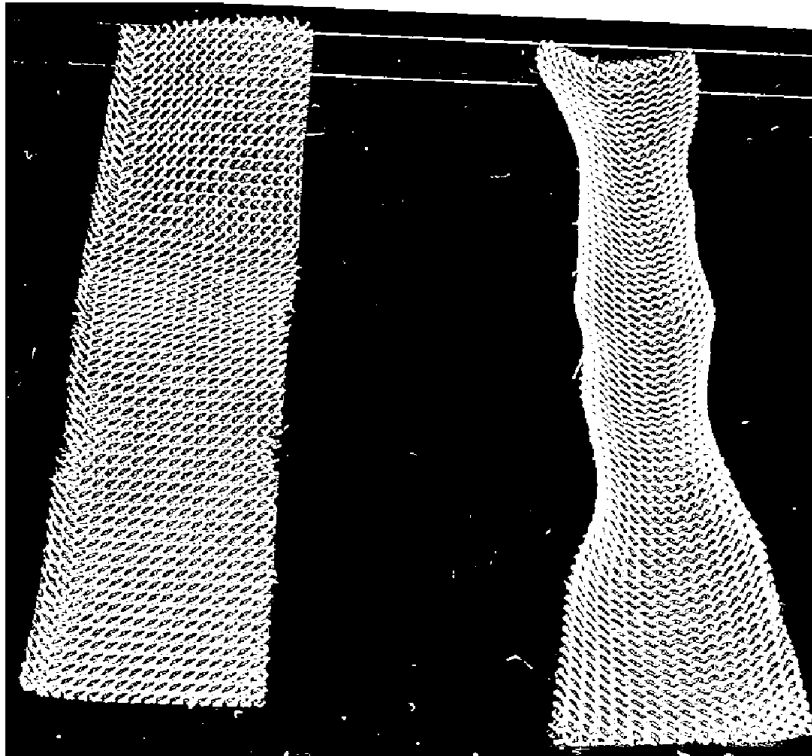

Figure 1 – Control mesh sample before and after the application of the force. A clear picture of mesh curling results.

Ethicon is also aware that the heavyweight, small pore nature of the Prolene mesh makes it more likely than lightweight, large pore, partially absorbable mesh materials to “fold up” following implantation. This folding up of the mesh has also been referred to as the “potato chip” phenomena, which is caused by the increased inflammatory response to the increased

⁴¹ ETH.MESH.09264884

⁴² ETH.MESH.03911107

weight and small pores of the current mesh.⁴³ Lightweight, large pore meshes tolerate compression much better than heavyweight Prolene mesh, which has pronounced edges and crumpling during tissue integration.⁴⁴ This folding of the mesh increases the amount of scar tissue formation and increases the likelihood of fibrotic bridging and scar plate formation of the mesh. In fact, in its 2004 product catalog, Ethicon advertised that its lighter weight, larger pore Vypro mesh had 60% less foreign body material compared to the Prolene mesh, and was less susceptible to the development of folded mesh post-implantation.⁴⁵



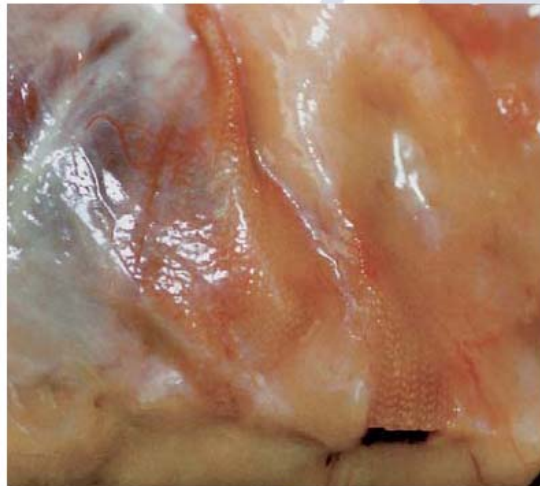

Traditional polypropylene mesh. 90 days post-implantation. Fold development (in-vivo study)



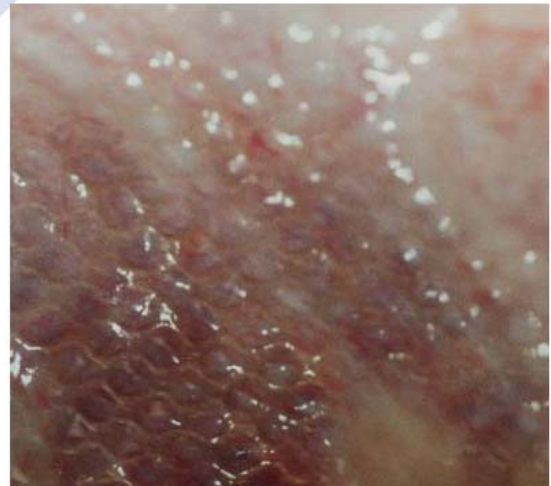

Lightweight VYPRO* II mesh. 90 days post-implantation. Fold-free incorporation (in-vivo study)

3. Ethicon's cutting process made the mesh even more dangerous

For Ethicon's mesh that is mechanically cut, fraying is inherent in the design of the device.⁴⁶ Stretching increases the probability of fraying, and when fraying occurs, the mesh narrows in places and particles break off and are lost from the mesh.⁴⁷ These defects in the mesh

⁴³ ETH.MESH.05918776

⁴⁴ ETH.MESH.05446129

⁴⁵ Ethicon 2004 product catalog

⁴⁶ ETH.MESH.00541379

⁴⁷ ETH.MESH.00541379

related to the mechanical cutting process lead to increased urinary retention, erosions, extrusions and exposures of the mesh into vaginal tissues, and particles of the mesh migrating into surrounding vaginal tissues causing pain.

Ethicon performed testing on TVT mechanically cut mesh samples where the mesh was stretched to 50% elongation and then measured for particle loss. Ethicon performed this test because based on their experience, 50% elongation was the estimated amount of force that is placed on the mesh during implantation.⁴⁸ In fact, one of Ethicon's Senior Engineers, Gene Kammerer stated that "it is my experience, after viewing many surgical procedures and performing numerous procedures on cadavers myself, that the mesh stretches approximately 50% at the maximum."⁴⁹ Testing done by Ethicon in 2002 showed that after elongation, some test articles lost up to 18% of their weight from particle loss.⁵⁰ A study published in 2004 by Pariente found that the TVT sling lost 8.5% of its particles during testing, more than 5 other competing slings.⁵¹ Another researcher found the TVT easily deforms when tensioned under the urethra, which results in fraying or tanged edges and thinning of the mesh.⁵² In fact, fraying during elongation was a major complaint of customers,⁵³ and was critical to the quality of the TVT device.⁵⁴ Physicians told Ethicon that particle loss from implanted mesh can migrate through vaginal tissues and cause pain.⁵⁵ The reason for the laser cut mesh project was to eliminate or reduce the release of these particles.⁵⁶

⁴⁸ ETH.MESH.01824104, ETH.MESH.00584811, ETH.MESH.00301874

⁴⁹ ETH.MESH.00584811; ETH.MESH.08334244

⁵⁰ ETH.MESH.04384185

⁵¹ ETH.MESH.01221055, Pariente et.al., An independent biomechanical evaluation of commercially available suburethral slings.

⁵² Moali et.al., Tensile properties of five commonly used mid-urethral slings relative to the TVT. Int Urogynecol J June 22, 2007

⁵³ ETH.MESH.10611169

⁵⁴ ETH.MESH.00301741

⁵⁵ ETH.MESH.05644164, ETH.MESH.03924557

⁵⁶ ETH.MESH.00301741

Ethicon continued to see problems with inconsistent tape width.⁵⁷ Doctors would report that the edges of the tape were crumbling, and that it got worse if the tape was stretched.⁵⁸ Ethicon knew that the mechanically cut mesh was more likely to curl and rope which reduces the area of mesh to a localized point, increasing the pressure and potentially causing urinary retention.⁵⁹ Ethicon also knew that the increased roping or deconstruction of the mesh knit due to the narrowing of the mesh could result in erosion.⁶⁰ In 2005, Ethicon tested laser cut mesh for the TVT and again performed a 50% elongation test of the material and compared that side by side with the mechanically cut mesh.⁶¹ Ethicon found that that the laser cut mesh substantially reduced the roping, curling, fraying and particle loss they were seeing with the mechanically cut mesh.⁶² However, as discussed below, laser cutting of the mesh introduced new and different problems.

The roping and fraying of the mechanically cut mesh results in increased particle loss and frayed and sharp edges, which result in erosions, extrusions, and exposures of the mesh into the vaginal tissue of patients causing pain, chronic pain, and dyspareunia. These problems, along with numerous other complications, are things I see on a daily basis in my clinical practice dealing with mesh complications, including Ethicon's TVT device. Ethicon has known that it was important to have a mesh that did not fray or have "spiky" or sharp edges in 1997 before the TVT product was even launched in the United States, when it was reported to Ethicon that a patient treated with Prolene had a vaginal erosion requiring trimming of the mesh.⁶³ Ethicon also

⁵⁷ ETH.MESH.12002601

⁵⁸ ETH.MESH.02180833

⁵⁹ ETH.MESH.01822361

⁶⁰ ETH.MESH.06696593

⁶¹ ETH.MESH.08334244-45

⁶² ETH.MESH.00526473

⁶³ ETH.MESH.12006257

knew that ideally, the Prolene mesh should have a smooth edge,⁶⁴ and that the mesh in the TVT should minimize abrasion.⁶⁵ Ethicon received multiple reports from patients of frayed mesh extruding through vaginal tissues causing pain both for women and their sexual partners.⁶⁶ The laser cut mesh created smooth or beaded edges in contrast to the sharp, spike-like edges of the mechanically cut mesh,⁶⁷ which reduced the possibility of vaginal erosion.

In 2005, Ethicon introduced laser cut mesh which decreased the likelihood of fraying mesh and in turn, substantially decreased the likelihood of these adverse events; yet Ethicon continued to sell the mechanically cut mesh for the TVT despite laser cut mesh being a safer option from the point of view of over-tensioning defects and complications. However, the laser cut mesh created another set of problems. In part due to the beaded edge, the laser cut mesh had different mechanical properties as compared to the mechanically cut mesh. Specifically, the laser cut mesh was stiffer, less flexible, and less elastic than the mechanically cut mesh.⁶⁸ These essential mesh properties affect how a plastic mesh performs when being implanted in the pelvic floor and change how much force the surgeon should use when implanting the mesh and setting the appropriate tension. As previously discussed, the tension in an implanted mesh can lead to complications such as pain, erosion, and damage to tissues and organs. Ethicon never warned doctors that the new laser cut mesh had different mechanical properties than the mechanically cut mesh. Instead, Ethicon assured doctors that the laser cut mesh was identical to the mechanically cut mesh.

Despite the fact that Ethicon introduced the option of laser cut mesh for the TVT in 2006, they continued to offer the mechanically cut mesh for financial reasons. The primary motivator

⁶⁴ ETH.MESH.09266457

⁶⁵ ETH.MESH.12009276

⁶⁶ ETH.MESH.02620914-02620917; ETH.MESH.02620964-02620968, 02621143-02621146, 02622276-02622279,

⁶⁷ ETH.MESH.09656790-09656795

⁶⁸ Deposition of David Robinson, MD, July 25, 2013 at 507:18-508:1 & 509:6-21

for continuing to sell the mechanically cut mesh was that they did not want to make obsolete the years of clinical data that were already available on the TVT.⁶⁹ In fact, Ethicon employees were reluctant to change the mesh at all because they wanted to continue to rely on the clinical data already established, most notably the Ulmsten/Nilsson series of clinical studies.⁷⁰ Ethicon instead chose to allow both meshes to “ski on the market” with the mechanically cut mesh being offered as the “Colonel’s original recipe” in order to maximize the sales of the product, initially only offering the laser cut mesh to those customers who asked for it.⁷¹

As a result of all of the defects and problems with the mesh in the TVT discussed above, the TVT device should not be implanted into the human body for use in the treatment of SUI. These defects and problems with the mesh lead to numerous injuries, including but not limited to pain, acute and chronic pelvic pain, vaginal pain, permanent dyspareunia, injury and pain to partner during sexual intercourse, negative impact on sexual function, the possibility of multiple pelvic erosions that can occur throughout one’s lifetime, vaginal scarring, vagina anatomic distortion, inability to remove the device, permanent risks for erosions, need for multiple surgical interventions, development of worsening incontinence and urinary dysfunction including urinary urgency, urinary urge incontinence, urinary retention, suprapubic pain, suprapubic numbness, pain with lifting, pain with ambulation, and pain with sitting.

4. Ethicon’s Prolene Mesh tested positive for Cytotoxicity

Cytotoxicity is the quality of being toxic to cells. If a woman’s tissues or organs are exposed to a cytotoxic substance, the cells can undergo necrosis and die rapidly, or they can undergo a form of controlled “cell death,” known as apoptosis⁷² It is my understanding that it is common for medical devices to be subjected to Cytotoxicity testing before they are marketed to

⁶⁹ ETH.MESH.03911107

⁷⁰ Deposition of Brigitte Hellhammer, MD, September 11, 2013 120-121; Deposition of Axel Arnaud, MD., July 19, 2013 35-37.

⁷¹ ETH.MESH.00526473, ETH.MESH.00687820

⁷² About Apoptosis. Apoptosis Interest group, National Institute of Health, November 13, 2009

doctors and patients. In support of its application to market the TVT in the United States, Ethicon did not perform any controlled clinical studies to determine the Cytotoxic potential of the TVT prior to marketing the device, but instead determined that the “long term clinical experience with PROLENE mesh indicated that Cytotoxicity testing would be sufficient to support the biocompatibility of this [mesh] component.”⁷³ Prior to the marketing the TVT device, the Prolene mesh had primarily been used in abdominal hernia repair, and had never before been specifically indicated for use in vaginal tissues. As a result, Ethicon’s conclusion that no new clinical or animal studies were needed to evaluate the Cytotoxic potential of the TVT mesh is questionable at best.

In fact, to this day, I am not aware of any long-term studies undertaken by Ethicon to determine whether or not the TVT mesh is clinically cytotoxic in women.⁷⁴ However, early clinical studies indicated that the TVT mesh did indeed have cytotoxic potential. Notably, the 2004 Wang study reported a defective healing rate of 2.2% in a series of 670 patients, and a persistent defective healing rate of 1%⁷⁵. While this study was not published until 2004, Ethicon had been advised that Dr. Wang had experienced 25 erosions from the TVT mesh, which he suspected was due to the body’s rejection of the Prolene mesh in 2002.⁷⁶

The initial Cytotoxicity testing of the TVT prototype device was conducted in March of 1997, and tested all components of the device together for a period of 24 hours. The results of this test indicated the mesh was severely cytotoxic.⁷⁷ Ethicon’s own Scotland lab performed follow-up testing, this time testing the needle, heat shrinking tube, sheath, and polypropylene mesh separately. In this test, the polypropylene mesh in the TVT again tested positive for

⁷³ ETH.MESH.08476210

⁷⁴ Dr. David Robinson deposition, September 11, 2013, 1101:24-1102:5

⁷⁵ Wang AC, et. al. A histologic and immunohistochemical analysis of defective vaginal tape healing after continence taping procedures: A prospective case-controlled pilot study. American Journal of Obstetrics

⁷⁶ ETH.MESH.03736989, ETH.MESH.00409674

⁷⁷ ETH.MESH.06851860 at ETH.MESH.06852121

marked cytotoxicity. Ethicon did a third and final test in July of 1997, which finally provided a non-cytotoxic result for the polypropylene mesh. Ethicon relied on the results of this final, July 1997 test in support of its application to market the TVT device, and did not report the two prior positive cytotoxic test results to the FDA, surgeons, or the public. Ethicon's own Worldwide Medical Director from 2005-2010 was not aware of these positive tests during his tenure.⁷⁸ Notably, even the 1997 ISO elution testing showed that the polypropylene mesh in the TVT was moderate to severely cytotoxic, while the ISO agarose diffusion testing showed the mesh was non-cytotoxic. Despite the positive ISO elution testing, and the two previous tests showing the mesh was Cytotoxic, Ethicon concluded that "the long history of safe clinical use of polypropylene as a mesh and suture products suggests strongly that the material is inherently biocompatible, and the potential Cytotoxicity observed is self-limiting and minimal when compared to the implantation procedure itself."⁷⁹ It is my opinion that based on the 3 positive cytotoxic test results, that Ethicon failed in its duty as a reasonable medical device manufacturer by not conducting long-term studies to assess the Cytotoxic potential of the TVT mesh prior to marketing the device in women. This is particularly true in light of the fact that the Prolene mesh had never before been indicated specifically for use in vaginal tissues, and that there was only limited, short term data for 200 patients on a prototype device available at the time the device was first sold in the United States. In addition, the reports of 25 tape erosions from Dr. Wang in 2002 should have triggered an additional testing and assessment of the cytotoxic potential of the TVT mesh, but no additional cytotoxic testing was done as a result of these reports.

⁷⁸ Dr. David Robinson deposition, September 11, 2013, 1094:19-1095:1.

⁷⁹ ETH.MESH.08476210

I have seen the clinical effects of the cytotoxic potential of the TVT mesh in my practice. When I have removed Prolene TVT mesh from a patient with a mesh erosion, the tissue surrounding the mesh frequently shows evidence of necrosis and cell death. This type of necrosis is typically due to either: toxins, infections, trauma, or some combination of the three.

5. The TVT design is flawed because there is no way to properly tension the TVT device to lack of uniformity and it shrinks, ropes, curls and deforms making it too difficult to tension properly

Proper tensioning of the TVT device is critical to ensure that the device is successful in its intended use to cure stress urinary incontinence and to prevent complications. However, the design of the TVT device is flawed because Ethicon cannot properly determine and/or instruct surgeons on the proper placement of the device and, in fact, Ethicon provides contradictory instructions on tensioning in its instructions for use.

It is known that improper tensioning of the TVT can lead to failure of the procedure, urinary retention, and well as urinary obstruction.⁸⁰ The fact that the cough test was necessary to properly tension the mesh was noted by Dr. Ulmsten in his original 1996 publication on the TVT, as well as the co-inventor of the TVT, professor Nilsson, who noted that there was a 15% difference in success rates between patients treated with the TVT under local anesthesia with a cough test, and under general anesthesia, where no cough test was possible.⁸¹ Despite being aware of this concern, Ethicon launched the TVT with an IFU that informed physicians that the procedure could be performed under general or local anesthesia, yet did not inform physicians that the success rate was much greater if performed under local anesthesia with a cough test.

⁸⁰ ETH.MESH.05222687

⁸¹ ETH.MESH.0404851

Too much tension on the mesh can also lead to vaginal or urethral erosions.⁸² In 2001, Ethicon medical directors recognized the need to have a standardized approach for tensioning the TVT and were working on a product which would avoid excessive tension on the mesh, but this product was never completed, and Ethicon never properly addressed how to instruct surgeons how to properly tension the mesh.

The IFU for the TVT provides insufficient and contradictory information on how to properly tension the TVT. In fact, Ethicon employees have acknowledged that the TVT has never truly been tension free, despite years of marketing it as such, and that they cannot accurately describe how to tension the mesh.⁸³ The IFU's Warnings and Precautions section cautions surgeons to "ensure that the tape is placed with minimal tension under the mid-urethra." Yet in the very same section, the surgeon is instructed to place the tape "tension-free" in the mid-urethral position to minimize the risk of de novo detrusor instability. Surgeons are told in the instruction section that once the tape is placed, they should pull the needles upwards "to bring the tape (sling) loosely, i.e. without tension, under the midurethra" and to adjust the tape so that leakage is limited to no more than one or two drops. The physician must put some kind of tension or force on the tape in order to limit the leakage.

The IFU's Adverse Reactions section says that over correcting, i.e. too much tension applied to the tape, may cause temporary or permanent lower urinary tract obstruction, yet the surgeon has been previously provided with five conflicting and confusing instructions to place the tape with (1) minimal tension, (2) tension-free, (3) loosely, (4) without tension, and (5) to adjust the tail of the TVT mesh until leakage is limited.⁸⁴ This leaves the physician with no clear, articulable standard on how to void the serious adverse reaction of urinary retention or urinary

⁸² ETH.MESH.05529653; ETH.MESH.0016113; ETH.MESH.05529274; ETH.MESH.04044797

⁸³ ETH.MESH.01784428; ETH.MESH..06861473

⁸⁴ TVT IFU

obstruction. Since it is generally impossible to adjust the tensioning more than 24 hours after an operation as tissue ingrowth begins to occur, a re-operation surgery is generally required to correct this adverse event. Therefore, it is particularly important for patient safety to determine and describe the proper tensioning of the device as part of the product design. In addition, IFU is silent of the fact that over tensioning can cause other adverse reactions as well, including vaginal or urethral erosion.

Moreover, Ethicon failed to inform that physicians that the mesh could shrink from 30-50% once the TVT was placed, which would affect the final placement and tensioning of the mesh, and failed to account for shrinkage in determining tensioning for the TVT.⁸⁵ Ethicon also failed to account for the effects that roping, curling, narrowing, and deformation of the mesh could have on tensioning. It is my opinion to a reasonable degree of medical certainty that Ethicon has failed in its duty as a reasonable medical device manufacturer by not developing and articulating clear and accurate instructions to surgeons on how to tension the mesh, rendering the device defective. It is also my opinion to a reasonable degree of medical certainty that Ethicon cannot develop and articulate clear and accurate instructions on how to properly tension the mesh as long as defects of heavyweight mesh shrinkage, roping, curling, narrowing, and deformation of the mesh exist as those defects create too many variations in the tensioning of the device to be overcome by instructions, no matter how well designed and articulated they may be.

6. The MSDS for the Prolene mesh states not to use with strong oxidizers like peroxides which can be abundantly found in the vagina

The polypropylene mesh in the TVT is made from plastic pellets supplied by Sunoco, a petrochemical company. Included with these plastic pellets is a material safety data sheet,

⁸⁵ Ethicon knew that polypropylene mesh would likely shrink after implantation, and used 30% as a rule of thumb for that shrinkage. ETH.MESH.03917375. Actual shrinkage rates vary based on the individual patient, type of mesh, and location of mesh in the body.

(MSDS) which is intended to provide those handling or working with the product instructions and information on how to handle the substance in a safe matter. The MSDS for the TVT polypropylene states:

Incompatibility

The following materials are incompatible with this product: Strong oxidizers such as chlorine, peroxides, chromates, nitric acid, perchlorates, concentrated oxygen, sodium hypochlorite, calcium hypochlorite and permanganates. Chlorine; Nitric acid;⁸⁶

While the plastic used to make the TVT mesh is also used in a number of other Ethicon products, including Prolene hernia mesh and Prolene sutures, this warning is particularly important as it applies to the TVT mesh, as the TVT mesh is intended to be placed in the vagina, which is a ready and natural source of peroxides, a strong oxidizer. Peroxides are regularly produced naturally by a woman's body. The Prolene hernia mesh is not intended to be placed in vagina, and the TVT mesh contains approximately 1,000 times more plastic material than a Prolene suture, so the clinical effects of oxidization would be markedly different between a suture and the TVT mesh.

This warning in the Prolene MSDS should have triggered an investigation into the effects that the naturally occurring oxidizers in the vaginal would have on the TVT mesh prior to Ethicon's marketing of the device, particularly with regard to oxidation and degradation of the mesh, as well as inflammation caused the presence of these naturally occurring substances in a woman's vagina. At the very least, Ethicon should have passed this warning along to surgeons and patients using the TVT mesh so they could make an informed choice about whether or not to use the device. However, no such warning regarding the TVT mesh's incompatibility with strong oxidizers has been communicated in the IFU, and Ethicon never did studies specifically

⁸⁶ Sunoco MSDS, 2003, 2005, 2009.

examining the clinical effect of these natural oxidizers on the TVT mesh. It is my opinion to a reasonable degree of medical certainty that Ethicon has failed in its duty as a reasonable medical device manufacturer by failing to include this warning in the IFU, and by failing to adequately study the clinical effects of the vagina's natural oxidizers on the TVT.

D. Ethicon Failed to Disclose and/or Downplayed Adverse Risks, Complications and Product Information in its Instructions for Use ("IFU") for the TVT

Ethicon's Instructions for Use ("IFU") fails to disclose important safety and risk information to physicians thereby compromising the ability for all levels of surgeons to adequately and appropriately consent their patients prior to the implantation of the TVT device. The IFU serves as the main modality for information regarding surgery. The IFU is the one document that Ethicon knew all surgeons see prior to the implantation of the TVT device.⁸⁷ In addition, according to Ethicon's Medical Director Piet Hinoul, physicians should be allowed to rely on the safety information in the IFU standing alone.⁸⁸ For this reason and according to Ethicon's own Regulatory and Medical Affairs, all risks associated with a medical device must be included in the products' IFU.⁸⁹ This is true so that all physicians know the safety and risk information known to a company and related to a specific product. In this case, the IFU for the TVT only lists the following information in its Adverse Risks Section for the TVT:

Adverse Reactions

- * Punctures or lacerations of vessels, nerves, bladder or bowel may occur during needle passage and may require surgical repair.
- * Transitory local irritation at the wound site and a transitory foreign body response may occur. This response could result in extrusion, erosion, fistula formation and inflammation.

⁸⁷ Deposition of Dr. Richard Isenberg November 6, 2013 566:4-8

⁸⁸ Deposition of Dr. Piet Hinoul, January 14, 2014, 1207:18-1208:11

⁸⁹ Deposition of Catherine Beath, July 12, 2012, 592:7-11, Deposition of Dr. Marty Weisberg, August 9, 2013, 959:19-960:15

* As with all foreign bodies, PROLENE mesh may potentiate an existing infection. The plastic sheath initially covering the PROLENE mesh is designed to minimize the risk of contamination.

* Over correction, i.e., too much tension applied to the tape may cause temporary or permanent lower urinary tract obstruction.

The IFU for the TVT fails to disclose numerous adverse risks, safety information and warnings that are associated with the product, including, among others, the following: Death, pain, chronic pelvic pain, permanent dyspareunia, permanent sexual dysfunction, injury and pain to partner during sexual intercourse, negative impact on sexual function, vagina anatomic distortion, inability to remove the device, permanent risks for erosions, surgical interventions, development of worsening incontinence and urinary dysfunction. My review of internal documents and the depositions of Ethicon employees reveals that Ethicon was aware of these risks before or at the time the TVT was first marketed and sold.⁹⁰ In my opinion, Ethicon's failure to warn of these significant risks makes the TVT defective.

Additionally, Ethicon not only failed to disclose certain defects related to the product in the IFU, they downplayed several of the actual defects. The defects related to the mesh that Ethicon failed to disclose in its IFU are as follows: roping, curling, fraying, particle loss, degradation, contraction and shrinkage, chronic foreign body reaction and decreased pore size. In addition, Ethicon failed to disclose risks and information related to cytotoxicity and the MSDS discussed above. Ethicon's decision to forgo adequate warnings of these defective characteristics of the TVT, also makes the TVT defective.

Ethicon also failed to include warnings in its IFU related to the increased risk of mesh extrusion in women with prior vaginal surgeries, vaginal atrophy, vaginal injury and post-

⁹⁰ Deposition of Piet Hinoul, June 27, 2013 552:2-9; Deposition of Catherine Beath, July 12, 2013; 608:13-20

operative infection.⁹¹ In addition, Ethicon failed to inform physicians that the TVT procedure performed under general anesthesia increases the risk of urinary retention, erosions and failure of the surgery. All of the above risks safety and warning information was known to Ethicon prior to or around the time that the TVT was first marketed. Finally, Ethicon did not tell physicians that the TVT device would not work as well in smokers or obese patients.⁹² Ethicon failed to act like a reasonable medical device manufacturer by failing to include the above risk, safety and warning information. The failure to include this information deprived physicians of the information and prevented them from truly and fully being able to consent their patients prior implanting TVT devices.

Ethicon also downplays and misrepresents significant information in its IFU related to certain mesh properties. Despite the significant amount of data regarding mesh-related inflammatory response, the original and the revised IFU for TVT claim that implantation of Gynecare TVT mesh “elicits a minimum to slight inflammatory reaction, which is transient”. This is not true as the inflammatory response is chronic according to my clinical experience with the mesh and the testimony of Ethicon Medical Directors David Robinson and Piet Hinoul and is extensively documented in dozens of dozens of Ethicon documents.⁹³

In addition, Ethicon states in its IFU that the mesh is not subject to degradation, which is also inconsistent with Ethicon internal studies and documents. In short, Ethicon not only failed to disclose certain risks associated with the product, it downplayed or inaccurately portrayed issues related to the mesh in the IFU. Thus, Ethicon failed to act like an appropriate medical device manufacturer in this regard. Ethicon prevented physicians from being able to have an

⁹¹ Deposition of Rick Isenberg, November 6, 2013 582:17-583:1, ETH.MESH.00159634 at 00159697; ETH.MESH.00203456. 92 ETH.MESH.00640394, Deposition of Aaron Kirkemo, January 7, 2014, 556:4-19; 556:24-557:1; 557:5-558:21

⁹³ Deposition of Dr. David Robinson, September 11, 2013, 1087:7-1089:15; Deposition of Dr. Piet Hinoul, January 14, 2014, 1192:4-1199:12; ETH.MESH.02340504 TVT IFU; ETH.MESH.00339437-442 “5 Years of Proven Performance” Feb 2002

appropriate and accurate informed consent discussion with their patients by concealing and misrepresenting this type of information. As a result, numerous patients have suffered injuries from the TVT device that were not disclosed to them as potential adverse risks related to the TVT.

Interestingly, in May 2015, Ethicon issued a new IFU which adds numerous new risks and warnings for the first time, including but not limited to acute and/or chronic pain, dyspareunia to patients and partners that may not resolve and that one or more revision surgeries maybe be necessary to treat adverse reactions.⁹⁴ As stated above, Ethicon had knowledge of these risks prior to the time the TVT was first marketed or sold.

E. Ethicon Failed To Conduct Appropriate Studies Related to the TVT

Ethicon has never conducted a long-term randomized controlled trial with safety as a primary endpoint.⁹⁵ There are also very few studies which have actually studied chronic, long-term pain with the TVT.⁹⁶ In addition, to my knowledge, with respect to studies performed by persons outside of Ethicon, very few are long term randomized controlled studies and none include a primary endpoint of safety.⁹⁷ There have also been recent studies that suggest that the studies assessing risks of synthetic mid-urethral slings to date are poor and that long term data or evidence lags behind shorter-term studies.⁹⁸

Ethicon routinely relies and promotes its products based on long-term data that originates from the original Ulmsten (and later Nillson) data and studies. However, the studies lack significant data and fail to consider or inquire about many safety risks on the original patient

⁹⁴ TVT IFU, May, 2015

⁹⁵ Trial Testimony of Piet Hinoul in Linda Batiste Trial, 3-27-14 pm 57:9-12, 57:9-12

⁹⁶ Deposition of Dr. David Robinson, September 11, 2013, 978:7-14

⁹⁷ Deposition of David Robinson, 977:2-18

⁹⁸ Ford, et. al. Mid-urethral sling operations for stress urinary incontinence in women (review). The Cochrane Library, DOI: 10-1002/14651858.CD006375.pub3 (2015); Blaivas, et. al. Safety considerations for synthetic sling surgery. Nat. Rev. Urol. 18 August 2015, e-publication ahead of print.

cohort. The Ulmsten/Nillson data is also biased in that Dr. Ulmsten had financial incentives to obtain certain results with his original studies and received numerous payments, consulting agreements and royalties related to the TVT and his involvement with Ethicon.

F. Ethicon Failed to Consider Numerous Known Risks and Hazards of the TVT in its Design Process

As part of its design process, Ethicon is required to look at the potential risks of the implant.⁹⁹ According to Ethicon's Former Medical Director, there is a very formal process related to FMEAs, failure modes and risk analysis in determining different ways that things go wrong.¹⁰⁰ In making these determinations about risks, Ethicon relies on medical expertise from urologist like me to project what potential harms might result based on experience and literature.¹⁰¹ According to Ethicon, a risk assessment is required to take into account all of the potential harms a product can cause once implanted.¹⁰²

I have reviewed the relevant risk assessment documents created as part of the design of the mechanical-cut TVT, including the Preventia risk analysis performed by Medscand AB in 2000 and the updated Risk Assessment done in 2002.¹⁰³ These risk assessments leave out or do not take into account numerous risks and complications related to the TVT, including roping, curling, deforming, fraying, particle loss, degradation, contraction and shrinkage, chronic foreign body reaction and decreased pore size due to its heavyweight and/or the fact that the device is impossible or difficult to remove. Based on testimony and internal documents I have reviewed and discussed above, Ethicon had knowledge of these risks at the time the TVT was launched.¹⁰⁴ As a result, Ethicon should have taken these into account during the design of the TVT and

⁹⁹ Deposition of Dr. Aaron Kirkemo, January 6, 2014, 36:15-38:16

¹⁰⁰ Deposition of Dr. Aaron Kirkemo, January 6, 2014, 36:15-38:16

¹⁰¹ Deposition of Dr. Aaron Kirkemo, January 6, 2014, 36:15-38:16

¹⁰² Deposition of Scott Ciarocca, March 29, 2012, 97:23-98:21

¹⁰³ ETH.MESH.01317508

¹⁰⁴ Deposition of Piet Hinoul, June 27, 2013 552:2-9; Deposition of Catherine Beath, July 12, 2013; 608:13-20

should have designed out these defects or warned about them. Because Ethicon failed to do so, the risks of the TVT are too great, and outweigh the benefits of the product.

For the reasons set forth above, Ethicon fell below the standard of care of a reasonable and prudent medical device manufacturer by using the old construction mesh in the TVT device as it should not be used in the pelvic floor when implanted in this manner. These design defects of the mesh and the TVT lead to long term complications, pain, acute and chronic pelvic pain, vaginal pain, permanent dyspareunia, injury and pain to partner during sexual intercourse, negative impact on sexual function, the possibility of multiple pelvic erosions that can occur throughout one's lifetime, vaginal scarring, vagina anatomic distortion, inability to remove the device, permanent risks for erosions, need for multiple surgical interventions, development of worsening incontinence and urinary dysfunction including urinary urgency, urinary urge incontinence, urinary retention, suprapubic pain, suprapubic numbness, pain with lifting, pain with ambulation, and pain with sitting.

V. Exhibits

My current curriculum vitae is attached as Exhibit A.

All materials that have been available to me to consider in support of my finding and opinions are included above and listed below in Exhibit B.

VI. Recent Testimony

I have testified as an expert at the following trial:

Coloplast A/S v. Generical Medical Devices; United States District Court – Western District of Washington at Tacoma Case No. C10-227BHS

Linda Gross et al. v. Gynecare, et al.; Superior Court of New Jersey Law Division – Middlesex County Case No. MID-L-9131-08

Diane Bellew v. Ethicon et al.; United States District Court, Southern District of West Virginia
Case No. 2:12-cv-22473

Janice L. St. Cyr v. C.R. Bard, Inc. et al.; United States District Court, Southern District of West
Virginia Case No. 2:14-cv-02313

Kathleen Stanbrough v. C.R. Bard, Inc. et al.; United States District Court, Southern District of
West Virginia Case No. 2:14-cv-06937

Sheila Sutton v. C.R. Bard, Inc. et al.; United States District Court, Southern District of West
Virginia Case No. 2:14-cv-00105

Pamela Ailey v Cook Medical, Inc., et al.; United States District Court, Southern District of West
Virginia Case No. 2:13-CV-20496

VII. Compensation

I am compensated for investigation, study and consultation in the case at the rate of
\$700.00 per hour.

February 1, 2016

DATE



DANIEL ELLIOTT, M.D.

Curriculum Vitae and Bibliography

Daniel S Elliott, MD

Present Academic Rank and Position

Consultant - Department of Urology, Mayo Clinic, Rochester, Minnesota	07/2003 - Present
Associate Professor of Urology - Mayo Clinic College of Medicine	01/2013 - Present

Education

Biola University - BS, Biological Science	1988
School of Medicine, Loma Linda University - MD	1993
Mayo School of Graduate Medical Education, Mayo Clinic College of Medicine - Internship, General Surgery	1993 - 1994
Mayo School of Graduate Medical Education, Mayo Clinic College of Medicine - Resident, Urologic Surgery	1994 - 1999
Baylor College of Medicine - Fellow, Neurourology, Urodynamics and Voiding Dysfunction	1999 - 2000

Certification

Board Certifications

American Board of Urology

Urology	2002 - 2012
Urology/Female Pelvic Medicine and Reconstructive Surgery	2013 - Present

Honors and Awards

AUA Resident Award - John D. Silbar North Central Section	10/1998
Urology Grant Recipient - Pfizer Scholars	01/1999
DeWeerd Travel Award Recipient - Awarding Organization	06/1999
Annual Audio-Visual Award - AUA - American Urological Association, Washington, District of Columbia	05/2011
Best Reviewer in 2011 Award - Urodynamics/Incontinence/Female Urology/Neurourology - The Journal of Urology	05/2012
Annual Audio-Visual Award - AUA - American Urological Association, San Diego, California	05/2013
Best Reviewer in 2012 Award - Urodynamics/Incontinence/Female Urology/Neurourology - The Journal of Urology	05/2013
Kelalis Resident Essay Competition - Minnesota Urological Society, Lakeland, Minnesota	02/2015
The North Central Traveling Fellowship Award - North Central Section American Urological Association	11/2015

Previous Professional Positions and Major Appointments

Senior Associate Consultant - Department of Urology, Mayo Clinic, Rochester, Minnesota	07/2000 - 06/2003
Assistant Professor of Urology - Mayo Clinic College of Medicine	04/2002 - 12/2012

Professional and Community Memberships, Societies, and Services

Professional Memberships and Services

American Association of Clinical Urologists	
Member	1998 - 2005
American Medical Association	
Member	1991 - 2001
American Urological Association	
Member	2000 - Present
European Association of Urology	
International Member	03/2013 - Present
Section of Female and Functional Urology	
International Member	04/2013 - Present
Section of Genitourinary Reconstructive Surgeons	
International Member	03/2013 - Present
Committee Member	04/2014 - Present
International Continence Society	
Member	2001 - Present
International Pelvic Pain Society	
Member	05/2014 - Present
International Urogynecologic Association	
Member	05/2013 - Present
International Urogynecologic Society	
Member	2003 - Present
Minimally Invasive Robotic Association	
Member	2005 - Present
Minnesota Medical Association	
Member	2002 - Present
Zumbro Valley Medical Society	
Member	2002 - Present
Minnesota Urological Society	
Member	2006 - Present
Olmsted County Medical Association	
Member	2002 - Present
Society for Urodynamics & Female Urology	
Member	2002 - Present
Education Committee	
Committee Member	08/2014 - Present
Society of Laparoendoscopic Surgeons	
Member	2005 - Present
Society of Urologic Prosthetic Surgeons	
Member	2005 - Present

Journal Responsibilities

Journal Editorial Responsibilities

Journal of Gynecology and Obstetrics
Editorial Board Member

Journal of Robotic Surgery

Consulting Editor

Journal Other Responsibilities

Archives of Gynecology and Obstetrics

Reviewer

Canadian Urological Association Journal

Reviewer

Cleveland Clinic Journal of Medicine

Reviewer

Contemporary Clinical Trials

Reviewer

European Journal of Obstetrics & Gynecology and Reproductive Biology

Reviewer

European Urology

Reviewer

International Urogynecology Journal

Reviewer

Journal of Endourology

Reviewer

Journal of Investigative Urology

Reviewer

Mayo Clinic Health Letter

Reviewer

Mayo Clinic Proceedings

Reviewer

Nature Clinical Practice Urology

Reviewer

Neurourology and Urodynamics

Reviewer

Obstetrics & Gynecology International Journal

Reviewer

The Journal of Urology

Reviewer

Urologia Internationalis

Reviewer

Educational Activities

Teaching Intramural

Prostate Pathology
Mayo Medical School
Rochester, Minnesota

03/2005

Institutional/Departmental Administrative Responsibilities, Committee Memberships, and Other Activities

Mayo Clinic

Mayo Clinic Formulary Committee

Committee Member

2000 - 2003

Mayo Clinic in Rochester

Department of Urology

Clinical Competency Committee

Chair

01/01/2015 - Present

Committee Member

10/15/2013 - Present

Clinical Practice Committee

Committee Member

2000 - 2004

Education Committee

Committee Member

02/11/2003 -
11/11/2008

Committee Member

10/15/2013 - Present

Presentations Extramural

National or International

Invited

Robotic Urogynecologic Surgery

03/2008

3rd Annual World Robotic Urology Symposium

Orlando, Florida

Robotic Sacrocolpopexy

01/2009

2009 International Robotic Urology Symposium (IRUS), Henry Ford Health System

Las Vegas, Nevada

Current Status Robotic GYN Surgery

01/2010

2010 International Robotic Urology Symposium (IRUS), Henry Ford Health System

Las Vegas, Nevada

Robotic Sacrocolpopexy

09/2010

28th World Congress on Endourology and SWL

Chicago, Illinois

Female Urology

09/2010

28th World Congress on Endourology and SWL

Chicago, Illinois

Optimizing Quality of Life With Regard to Urologic Function After Sacrectomy

01/2013

The 4th Annual Sacral Tumor Study Group Conference, Massachusetts General
Hospital

Boston, Massachusetts

A Comparison of Artificial Urinary Sphincter Device Outcomes Among Patients With
and Without Diabetes

02/2015

Society for Urodynamics, Female Pelvic Medicine and Urogenital Reconstruction
(SUFU)

Scottsdale, Arizona

A Prospective Evaluation of Complications After Artificial Urinary Sphincter Placement and Their Impact on Device Survival 02/2015
Society for Urodynamics, Female Pelvic Medicine and Urogenital Reconstruction (SUFU)
Scottsdale, Arizona

Autologous Transobturator Urethral Sling Placement for Female Stress Urinary Incontinence 02/2015
Society for Urodynamics, Female Pelvic Medicine and Urogenital Reconstruction (SUFU)
Scottsdale, Arizona

Effects of Radiation Therapy on Device Survival Among Individuals with Artificial Urinary Sphincters 02/2015
Society for Urodynamics, Female Pelvic Medicine and Urogenital Reconstruction (SUFU)
Scottsdale, Arizona

Holmium Laser Excision of Genitourinary Mesh Exposure Following Anti-Incontinence Surgery: Minimum 6 Month Follow-up 02/2015
Society for Urodynamics, Female Pelvic Medicine and Urogenital Reconstruction (SUFU)
Scottsdale, Arizona

Outcomes for Artificial Urinary Sphincter Placement After Prior Male Urethral Sling Failure 02/2015
Society for Urodynamics, Female Pelvic Medicine and Urogenital Reconstruction (SUFU)
Scottsdale, Arizona

The Effect of BMI on Primary Artificial Urinary Sphincter Outcomes Among Males with Stress Urinary Incontinence 02/2015
Society for Urodynamics, Female Pelvic Medicine and Urogenital Reconstruction (SUFU)
Scottsdale, Arizona

Treatment of Bladder and Urethral Mesh Erosion: Remove and Reconstruct 02/2015
Society for Urodynamics, Female Pelvic Medicine and Urogenital Reconstruction (SUFU)
Scottsdale, Arizona

Urethral Management During Artificial Urinary Sphincter Explantation for Erosion 02/2015
Society for Urodynamics, Female Pelvic Medicine and Urogenital Reconstruction (SUFU)
Scottsdale, Arizona

Male Urinary Incontinence Management 05/2015
Association Française d’Urologie (AFU) / American Urological Association (AUA)
New Orleans, Louisiana

Negative Impact of Prior Sling on AUS Device Survival 11/2015
North Central Section of the American Urological Association (AUA)
United States of America

Oral

Long Term Follow-Up of Endoscopically Treated Upper Tract Transitional Cell Carcinoma 04/1995
American Urological Association Annual Meeting
Las Vegas, Nevada

Long Term Analysis of 323 AMS 800 Artificial Urinary Sphincters 05/1996
Urodynamics Subsection Meeting, American Urological Association
Orlando, Florida

Transabdominal Enzymatic Ablation of the Prostate in the Canine Model: Evaluation for Use for the Treatment of Outflow Obstruction Due to Benign Prostatic Hyperplasia 05/1996
Urodynamics Subsection Meeting, American Urological Association
Orlando, Florida

Analysis of Functional Durability of AMS 800 Artificial Urinary Sphincter: The Mayo Clinic Results 04/1997
American Urological Association Annual Meeting
New Orleans, Louisiana

Long Term Follow-Up Primary Realignment of Urethral Disruption Following Pelvic Fracture 04/1997
American Urological Association Annual Meeting
New Orleans, Louisiana

Does Reoperation on an Artificial Urinary Sphincter Increase the Likelihood for Further Reoperations for Mechanical or Nonmechanical Failure? 06/1998
American Urological Association Annual Meeting
San Diego, California

Is Nephroureterectomy Necessary in All Cases of Upper Tract Transitional Cell Carcinoma? Long Term Results of Conservative Endourology Management of Upper Tract Transitional Cell Carcinoma in Individuals with Normal Contralateral Kidneys 05/1999
American Urological Association Annual Meeting
Dallas, Texas

Durability of Cadaveric Pubovaginal Sling 06/2001
American Urological Association Annual Meeting
Anaheim, California

Does the Addition of Antibiotic Prophylaxis to CIC Alter the Incidence of UTI? 06/2002
American Urological Association Annual Meeting

Orlando, Florida

Surgical Approach for Placement of SPARC Suburethral Sling 10/2002
North Central Section, American Urological Association
Chicago, Illinois

SPARC suburethral sling: technique and results (Video Presentation) 11/2002
Western Section, American Urological Association
Kauai, Hawaii

Robotic laparoscopic sacrocolpopexy: new surgical technique for the treatment of 04/2003
vaginal vault prolapse (Video Presentation)
American Urological Association
Chicago, Illinois

08/2004
Colloquium-ICS/IUGA 2004
Paris, France

Robotic-Assisted Laparoscopic Management of Vaginal Vault Prolapse 12/2005
Minimally Invasive Robotics Association
Innsbruck, Austria

Advancement in Salvage Procedure Following Failed Artificial Urinary Sphincter: 05/2006
Tandem Transcortical Artificial Urinary Sphincter Cuff Technique (Video
Presentation)
American Urological Association
Atlanta, Georgia

Tandem Transcortical Artificial Urinary Sphincter Cuff Salvage Technique 10/2006
Following Previous Cuff Erosion and Infection: Surgical Description and Outcome
Western Section, American Urological Association
Maui, Hawaii

Assessment of Durability of Robotic Sacrocolpopexy for the Treatment of Vaginal 01/2007
Vault Prolapse
Minimally Invasive Robotics Association
New York, New York

Minimally Invasive Advances: Stress Incontinence 02/2007
Mayo Clinic Rochester, Department of Urology
Kohala Coast, Hawaii

Treatment Options for the Failed Sling 02/2007
Mayo Clinic Rochester, Department of Urology
Kohala Coast, Hawaii

05/2007
American Urological Association Annual Meeting

Anaheim, California

Robotics use in Gynecology: the Mayo Clinic experience 06/2007
Robotic Surgery: Facts or Fiction?
Milano, Italy

Indication and Management of Artificial Urinary Sphincter 10/2007
7th Osijek Urological Days
Osijek, Croatia

Robotics Use in Gyenocology 10/2007
7th Osijek Urological Days
Osijek, Croatia

Robotic Urogynecologic Surgery 03/2008
3rd Annual World Robotic Urlogy Symposium
Orlando, Florida

Latest Advances and Treatment of Complications in Minimally Invasive Treatments 05/2008
for Stress Incontinence
American Urological Association (AUA)
Orlando, Florida

Severe, recurrent bladder neck contracture after prostatectomy: Salvage with 05/2008
urethral wall stent(Video and Poster Presentation)
American Urological Association (AUA)
Orlando, Florida

Surgical Advances of Stress Urinary Incontinence 05/2008
Indian American Urological Association (IAUA)
Orlando, Florida

Robotic Sacrocolpopexy 01/2009
International Robotic Urology Symposium, Henry Ford Health System
Las Vegas, Nevada

Management of Complications Following Anti-Incontinence Procedures 02/2009
Mayo Clinic, Department of Urology, Rochester Meeting
Kona, Hawaii

Minimally Invasive Advances: Stress Incontinence 02/2009
Mayo Clinic, Department of Urology, Rochester Meeting
Kona, Hawaii

Overactive Bladder: Current Concepts of Management 02/2009
Mayo Clinic, Department of Urology, Rochester Meeting
Kona, Hawaii

American Urological Association (AUA) Chicago, Illinois	04/2009
Robotic repair for vaginal prolapse has significant benefits North Central Section of the AUA - 83rd Annual Meeting Scottsdale, Arizona	11/2009
Current Status Robotic GYN Surgery International Robotic Urology Symposium, Henry Ford Health System Las Vegas, Nevada	01/2010
Robotics for Female Pelvic Reconstruction: Who, When and What? American Urological Association (AUA) San Francisco, California	05/2010
Results of Urethral Wrap As Salvage Treatment Option Following Multiple Failed Artificial Urinary Sphincters North Central Section of the AUA Chicago, Illinois	09/2010
Small intestinal submucosa urethral wrap as a salvage treatment option following multiple failed artificial urinary sphincters Audio-Visual American Urological Association (AUA) Washington, District of Columbia	05/2011
Long-Term Results of Small Intestinal Submucosa at Artificial Urinary Sphincter Placement for Management of Persistent / Recurrent Incontinence Following Multiple Sphincter Failures and Erosions North Central Section of the AUA Rancho Mirage, California	10/2011
OAB Current Concepts and Management Mayo Clinic Reviews in Urology Kohala Coast, Hawaii	02/2012
Transvaginal Mesh Kits Complications and Alternatives Mayo Clinic Reviews in Urology Kohala Coast, Hawaii	02/2012
Treatment and Evaluation of the Complicated Artificial Urinary Sphincter Patient Mayo Clinic Reviews in Urology Kohala Coast, Hawaii	02/2012
Vaginal Mesh for POP: what's the data show? American Urological Association (AUA) Atlanta, Georgia	05/2012

How do different centres perform Robot-assisted-Sacrocolpopexy? 4th Annual Society of European Robotic Gynecological Surgery (SERGS) Marseille, France	06/2012
Comparative Surgical Complications of the Robotic Sacrocolpopexy for Pelvic Organ Prolapse vs. Traditional Transabdominal Sacrocolpopexy European Robotic Urology Symposium (ERUS) London, United Kingdom	09/2012
Infection of Antibiotic-Coated Artificial Urinary Sphincters North Central Section of the AUA Chicago, Illinois	10/2012
Effect of prior radiotherapy and ablative therapy on surgical outcomes for the treatment of rectourethral fistulas Society of Urodynamics, Female Pelvic Medicine & Urogenital Reconstruction (SUFU) Las Vegas, Nevada	02/2013
Impact of Patient Obesity on Robotic Sacrocolpopexy for the Treatment of Vaginal Vault Prolapse Society of Urodynamics, Female Pelvic Medicine & Urogenital Reconstruction (SUFU) Las Vegas, Nevada	02/2013
Robotic Transvesical Rectourethral Fistula Repair Following a Robotic Radical Prostatectomy (Video Presentation) Society of Urodynamics, Female Pelvic Medicine & Urogenital Reconstruction (SUFU) Las Vegas, Nevada	02/2013
The Impact of Prior Radiotherapy on Outcomes Following Surgical Repair of a Rectourethral Fistula in Men with Prostate Cancer Society of Urodynamics, Female Pelvic Medicine & Urogenital Reconstruction (SUFU) Las Vegas, Nevada	02/2013
Effect of prior radiotherapy and ablative therapy on surgical outcomes for the treatment of rectourethral fistulas American Urological Association (AUA) San Diego, California	05/2013
Impact of Patient Obesity on Robotic Sacrocolpopexy for the Treatment of Vaginal Vault Prolapse American Urological Association (AUA) San Diego, California	05/2013
Long Term Risk for Repeat Anti-Incontinence Surgery following Urethrolisis: A Review of 100 Patients American Urological Association (AUA) San Diego, California	05/2013

Long-Term Outcomes of Patients Undergoing the Standard Versus Modified (5 Points of Fixation, 1 Point of Plication) Technique for Virtue Male Sling Placement (Video Presentation) American Urological Association (AUA) San Diego, California	05/2013
Robotic Transvesical Rectourethral Fistula Repair Following a Robotic Radical Prostatectomy (Video Presentation) American Urological Association (AUA) San Diego, California	05/2013
The Impact of InhibiZone on Artificial Urinary Sphincter Infection Rate American Urological Association (AUA) San Diego, California	05/2013
Impact of patient obesity on robotic sacrocolpopexy for the treatment of vaginal vault prolapse 3rd International Meeting "Challenges in Endourology & Functional Urology" Paris, France	06/2013
Long-Term Outcomes for Artificial Urinary Sphincter Reimplantation Following Prior Device Explantation for Erosion and/or Infection South Central Section of the AUA Chicago, Illinois	09/2013
Effect of prior radiotherapy and ablative therapy on surgical outcomes for the treatment of rectourethral fistulas 2nd Joint Section Meeting of ESFFU, ESGURS, and ESOU Tübingen, Germany	10/2013
Impact of patient obesity on robotic sacrocolpopexy for the treatment of vaginal vault prolapse 2nd Joint Section Meeting of ESFFU, ESGURS, and ESOU Tübingen, Germany	10/2013
Long Term Risk for Need to Repeat Anti-Incontinence Surgery Following Urethrolisis: A Review of 144 Patients North Central Section of the AUA Naples, Florida	10/2013
Long-term impact of artificial urinary sphincter reimplantation following prior device explantation for erosion and/or infection 2nd Joint Section Meeting of ESFFU, ESGURS, and ESOU Tübingen, Germany	10/2013
Long-Term Outcomes for Artificial Urinary Sphincter Reimplantation after Explanation for Erosion or Infection North Central Section of the AUA Naples, Florida	10/2013

Simultaneous Cuff-Only Artificial Urinary Sphincter at Augmentation Cystoplasty in Children and Young Adults North Central Section of the AUA Naples, Florida	10/2013
Long-Term Device Outcomes for Artificial Urinary Sphincter Reimplantation Following Prior Explantation for Erosion or Infection Society of Urodynamics Female Pelvic Medicine & Urogenital Reconstruction Miami, Florida	02/2014
Risk Factors for Intraoperative Conversion During Robotic Sacrocolpopexy Society of Urodynamics Female Pelvic Medicine & Urogenital Reconstruction Miami, Florida	02/2014
Results of artificial urinary sphincter reimplantation following previous erosion and/or infection 29th Annual Congress of the European Association of Urology Stockholm, Sweden	04/2014
Autologous Transobturator Mid-Urethral Sling Placement: A Novel Outpatient Procedure for Female Stress Urinary Incontinence (Video Presentation) American Urological Association (AUA) Orlando, Florida	05/2014
Surgical Management of Female Benign Urethral Stricture Disease: A Ten Year Experience American Urological Association (AUA) Orlando, Florida	05/2014
Autologous Transobturator Mid-Urethral Sling Placement for Female Stress Urinary Incontinence (Video Presentation) North Central Section of the American Urological Association (AUA) Chicago, Illinois	09/2014
Urethral Management at the Time of Artificial Urinary Sphincter Erosion, Is Urethral Catheterization Alone Enough? North Central Section of the American Urological Association (AUA) Chicago, Illinois	09/2014
Holmium Laser Excision of Genitourinary Mesh Exposure Following Anti-Incontinence Surgery: Minimum 6 Month Follow-up American Urological Association (AUA) New Orleans, Louisiana	05/2015
A Comparison of Artificial Urinary Sphincter Device Outcomes Among Patients with and Without Diabetes North Central Section of the American Urological Association (AUA) Amelia Island, Florida	11/2015

Autologous Transobturator Urethral Sling Placement for Female Stress Urinary Incontinence North Central Section of the American Urological Association (AUA) Amelia Island, Florida	11/2015
Effects of Radiation Therapy on Device Survival Among Individuals with Artificial Urinary Sphincters North Central Section of the American Urological Association (AUA) Amelia Island, Florida	11/2015
Infection/Erosion Rates for Artificial Urinary Sphincter Revision After Mechanical Device Failure or Urethral Atrophy North Central Section of the American Urological Association (AUA) Amelia Island, Florida	11/2015
Long Term Continence Outcomes and Retreatment Rates Following Artificial Urinary Sphincter Placement: An Analysis of 1082 Cases at Mayo Clinic North Central Section of the American Urological Association (AUA) Amelia Island, Florida	11/2015
The Prospective Impact of Body Mass Index on Primary Artificial Urinary Sphincter Outcomes Among Males with Stress Urinary Incontinence North Central Section of the American Urological Association (AUA) Amelia Island, Florida	11/2015

Poster

Robot-Assisted Laparoscopic Sacrocolpopexy for Treatment of High Grade Vaginal Vault Prolapse: Surgical Technique and Initial Experience 29th Congress of the Societe Internationale d'Urologie Paris, France	09/2007
Robot Sacrocolpopexy: A Review of the Learning Curve in Fifty Cases 4th World Congress on Controversies in Urology (CURy) Paris, France	01/2011
Impact of Radiotherapy on Surgical Repair and Outcomes in Patients with Rectourethral Fistula. 67th Annual Meeting of the Canadian Urological Association Alberta, Canada	06/2012
Outcomes and Predictors of Reoperation After Sling Release Surgery American Urological Association (AUA) Orlando, Florida	05/2014
Term Device Outcomes for Artificial Urinary Sphincter Reimplantation Following Prior Explantation for Erosion or Infection American Urological Association (AUA) Orlando, Florida	05/2014

Factors Associated with Intraoperative Conversion During Robotic Sacrocolpopexy 09/2014
North Central Section of the American Urological Association (AUA)
Chicago, Illinois

A Prospective Evaluation of Complications After Artificial Urinary Sphincter 05/2015
Placement and Their Impact on Device Survival
American Urological Association (AUA)
New Orleans, Louisiana

Artificial Urinary Sphincter Outcomes in Octogenarians 05/2015
American Urological Association (AUA)
New Orleans, Louisiana

Effects of Radiation Therapy on Device Survival Among Individuals with Artificial 05/2015
Urinary Sphincters
American Urological Association (AUA)
New Orleans, Louisiana

Perioperative Impact of Androgen Deprivation Therapy on Artificial Urinary 10/2015
Sphincter Placement
Western Section of the AUA
Indian Wells, California

The Protective Impact of Body Mass Index on Primary Artificial Urinary Sphincter 10/2015
Outcomes Among Males with Stress Urinary Incontinence
South Central Section of the American Urological Association (AUA)
Scottsdale, Arizona

Regional

Invited

Rectocele 10/2004
Office of Women's Health brown bag
Rochester, Minnesota

Incontinence and Other Urological Issues 08/2007
Radio Broadcast, Hosted by Dr. Thomas Shives
HealthLine - KROC Radio
Rochester, Minnesota

A Practical Approach to Treating Incontinence 10/2008
Clinical Reviews, Rochester Civic Center
Rochester, Minnesota

A Practical Approach to Treating Incontinence 11/2008
Clinical Reviews, Rochester Civic Center
Rochester, Minnesota

Incontinence and Other Urological Issues 03/2010
Radio Broadcast, Hosted by Dr. Thomas Shives
Medical Edge Weekend - KROC Radio
Rochester, Minnesota

Urinary Incontinence 03/2011
Radio Broadcast, Hosted by Dr. Thomas Shives
Medical Edge Weekend - KROC Radio
Rochester, Minnesota

Incontinence: Causes and Treatments 02/2013
Prostate Cancer Support Group
Rochester, Minnesota

Urinary Incontinence 05/2014
Radio Broadcast, Hosted by Dr. Thomas Shives
Medical Edge Weekend - KROC Radio
Rochester, Minnesota

Autologous Transobturator Urethral Sling Placement for Female Stress Urinary Incontinence 03/2015
Minnesota Urological Society (MUS) Spring Seminar
Minneapolis, Minnesota

Management of Concomitant SUI and Stricture Disease 08/2015
2015 Mayo Clinic Updates in Urology and Case Conference Program Schedule
Rochester, Minnesota

Managing the Mesh Mess - Diagnosing and Managing Mesh Complications and Non-Mesh Alternatives 08/2015
2015 Mayo Clinic Updates in Urology and Case Conference Program Schedule
Rochester, Minnesota

Surgical Tips to Optimize Outcomes of AUS Placement 08/2015
2015 Mayo Clinic Updates in Urology and Case Conference Program Schedule
Rochester, Minnesota

Incontinence 12/2015
Radio Broadcast, Hosted by Tracy McCray
Mayo Clinic Radio
Rochester, Minnesota

Oral

Paratesticular Angiomyofibroblastoma 09/1995
North Central Section, American Urological Association
Minneapolis, Minnesota

Does the Degree of Preoperative Elevation PSA Exclude a Patient for 10/1996

Consideration for Radical Retropubic Prostatectomy?
North Central Section, American Urological Association
Tucson, Arizona

Does Reoperation of an Artificial Sphincter Place the Patient at an Increased Risk for Subsequent Reoperation 10/1998
North Central Section, American Urological Association
Amelia Island, Florida

Combined Stent and Artificial Urinary Sphincter for Management of Severe Recurrent Bladder Neck Contractures and Stress Incontinence after Prostatectomy: A Long-Term Evaluation. 10/2000
North Central Section, American Urological Association
Phoenix, Arizona

Does Nocturnal Deactivation of the Artificial Urinary Sphincter Lessen the Risk for Urethral Atrophy? 10/2000
North Central Section, American Urological Association
Phoenix, Arizona

Is Fascia Lata Allograft Material Trustworthy for Pubovaginal Sling Repair 10/2000
North Central Section, American Urological Association
Phoenix, Arizona

Robotics Surgery for Vaginal Prolapse 06/2007
Controversies in Women's Health Symposium 2007
Nisswa, Minnesota

Unclassified

Artificial Urinary Sphincter Mechanical Failures: Is It Better To Replace The Entire Device Or Just The Malfunctioning Component? 02/2016
Society for Urodynamics, Female Pelvic Medicine and Urogenital Reconstruction (SUFU)

Effects Of Smoking Status On Device Survival Among Individuals Undergoing Artificial Urinary Sphincter Placement 02/2016
Society for Urodynamics, Female Pelvic Medicine and Urogenital Reconstruction (SUFU)

Long-Term Outcomes Following Artificial Urinary Sphincter Placement: An Analysis Of 1082 Cases At Mayo Clinic 02/2016
Society for Urodynamics, Female Pelvic Medicine and Urogenital Reconstruction (SUFU)

Long-Term Subjective And Functional Outcomes Of Primary And Secondary Artificial Urinary Sphincter Implantations Among Men With Stress Urinary Incontinence 02/2016
Society for Urodynamics, Female Pelvic Medicine and Urogenital Reconstruction (SUFU)

Predictors Of Poor Patient Satisfaction Following Primary AUS Placement Among Men With And Without A Prior History Of Radiation 02/2016
Society for Urodynamics, Female Pelvic Medicine and Urogenital Reconstruction (SUFU)

Temporal Pattern Of Artificial Urinary Sphincter (AUS) Cuff Erosions Indicating Differing Etiologies Of AUS Cuff Erosions 02/2016
Society for Urodynamics, Female Pelvic Medicine and Urogenital Reconstruction (SUFU)

Visiting Professorship

Visiting Professorships

Minnesota Urological Society Pyelogram Conference 11/07/2014
The Artificial Urinary Sphincter: Proper Patient Selection, Implantation and Troubleshooting
Lakeland, Minnesota, United States of America

University of California Irvine 03/16/2015
AUS: Patient Selection and Complications Management
Irvine, California, United States of America

Research Grants Awarded

Completed Grants

Federal

Co-Investigator Selenium and Vitamin E Cancer Prevention Trial (SELECT). Funded by 01/2010 - 12/2010
National Cancer Institute. (U10 CA 37429-SELECT)

Industry

Principal Investigator Are There Histological and Tensile Strength Variations in Autologous, 10/2002 - 09/2003
Allograft and SIS Pubovaginal Slings Over Time Using the Rabbit Model. Funded by Mentor Corporation. (MENTOR #5, 1A4575)

Co-Investigator Single Looped Mechanical Urinary Sphincter: Determination of 10/1995 - 12/1995
Required Urethral Constriction Forces to Provide Adequate Urinary Continence in the Canine Model. Funded by Dacomed, Inc.. (Dacomed #1)

Co-Investigator Clinical Investigation of the Safety and Performance of Timm Medical 06/1999 - 02/2005
Technologies' Artificial Urinary Sphincter (TIMM-AUS). Funded by Timm Medical Technologies. (Timm # 1)

Co-Investigator A Randomized, Double-Blind, Parallel-Group Study to Investigate the 07/1999 - 12/2003
Effects of a Single Oral Dose of L-753099 Compared to Placebo and Tolerodine on Urodynamic Parameters in Healthy Male Volunteers. Funded by Merck & Co., Inc.. (Merck 138)

Co-Investigator The Safety, Local Tolerability, Pharmacokinetics, and Risk Benefit of 01/2001 - 12/2003
Oxybutynin Transvaginal Rings (TVR) in Women with a History of Overactive Bladder. Funded by Advanced Biologics. (BIOLOGICS #1)

Co-Investigator An Eight-Week, Double-Blind, Randomized, Parallel Group Design, 06/2001 - 07/2003
Multicenter Study of FLOMAX Capsules, 0.4 mg Daily Vs. Placebo, in
Female Patients w/ Lower Urinary Tract Symptoms (LUTS) w/ a
Significant Component of Voiding Symptoms. Funded by Boehringer
Ingelheim. (BOEHRINGER #34)

Co-Investigator Veritas Collagen Matrix Urological Sling Postmarketing Clinical Study 10/2001 - 09/2003
Protocol. Funded by Bio-Vascular, Inc.. (BIOVASCULAR #1)

Mayo Clinic

Principal Transurethral Enzymatic Ablation of the Prostate (TEAP); Short-term 09/1995 - 12/2003
Investigator Concentration Study. Funded by Department Discretionary Funds.
(Immuno 2)

Bibliography

Peer-reviewed Articles

1. Gleason PE, **Elliott DS**, Zimmerman D, Smithson WA, Kramer SA. Metastatic testicular choriocarcinoma and secondary hyperthyroidism: case report and review of the literature. J Urol. 1994 Apr; 151(4):1063-4. PMID:8126794
2. **Elliott DS**, Blute ML, Patterson DE, Bergstralh EJ, Segura JW. Long-term follow-up of endoscopically treated upper urinary tract transitional cell carcinoma. Urology. 1996 Jun; 47(6):819-25. PMID:8677570 DOI:10.1016/S0090-4295(96)00043-X
3. **Elliott DS**, Barrett DM. Long-term followup and evaluation of primary realignment of posterior urethral disruptions. J Urol. 1997 Mar; 157(3):814-6. PMID:9072573
4. **Elliott DS**, Barrett DM. The artificial urinary sphincter in the female: indications for use, surgical approach and results. Int Urogynecol J Pelvic Floor Dysfunct. 1998; 9(6):409-15. PMID:9891964
5. **Elliott DS**, Barrett DM. Mayo Clinic long-term analysis of the functional durability of the AMS 800 artificial urinary sphincter: a review of 323 cases. J Urol. 1998 Apr; 159(4):1206-8. PMID:9507835
6. Brown JA, **Elliott DS**, Barrett DM. Postprostatectomy urinary incontinence: a comparison of the cost of conservative versus surgical management. Urology. 1998 May; 51(5):715-20. PMID:9610584
7. **Elliott DS**, Barrett DM. The artificial genitourinary sphincter. Digital Urology Journal. 1998 Jul.
8. **Elliott DS**, Timm GW, Barrett DM. An implantable mechanical urinary sphincter: a new nonhydraulic design concept. Urology. 1998 Dec; 52(6):1151-4. PMID:9836575
9. **Elliott DS**, Boone TB. Urethral devices for managing stress urinary incontinence. Journal of Endourology. 2000 Feb; 14(1):79-83. PMID:10735576
10. **Elliott DS**, Barrett DM. Artificial urinary sphincter implantation using a bulbous urethral cuff: perioperative care. Urol Nurs. 2000 Apr; 20(2):89-90, 95-8. PMID:11998129
11. Frank I, **Elliott DS**, Barrett DM. Success of de novo reimplantation of the artificial genitourinary sphincter. J Urol. 2000 Jun; 163(6):1702-3. PMID:10799164
12. Petrou SP, **Elliott DS**, Barrett DM. Artificial urethral sphincter for incontinence. Urology. 2000 Sep 1; 56(3):353-9. PMID:10962293
13. **Elliott DS**, Boone TB. Is fascia lata allograft material trustworthy for pubovaginal sling repair? Urology. 2000 Nov 1; 56(5):772-6. PMID:11068297
14. **Elliott DS**, Boone TB. Recent advances in the management of the neurogenic bladder. Urology. 2000 Dec 4; 56(6 Suppl 1):76-81. PMID:11114567
15. **Elliott DS**, Boone TB. Combined stent and artificial urinary sphincter for management of severe recurrent bladder neck contracture and stress incontinence after prostatectomy: a long-term evaluation. J Urol. 2001 Feb; 165(2):413-5. PMID:11176385 DOI:10.1097/00005392-200102000-00014
16. **Elliott DS**, Mutchnik S, Boone TB. The "bends" and neurogenic bladder dysfunction. Urology. 2001 Feb; 57(2):365. PMID:11182361
17. Kim IY, **Elliott DS**, Husmann DA, Boone TB. An unusual presenting symptom of sarcoidosis: neurogenic

bladder dysfunction. J Urol. 2001 Mar; 165(3):903-4. PMID:11176503

18. Petrou SP, **Elliott DS**. Artificial urethral sphincter for incontinence in adults. Drugs Today (Barc) 2001 Apr; 37(4):237-244. PMID:12768224
19. **Elliott DS**, Barrett DM, Gohma M, Boone TB. Does nocturnal deactivation of the artificial urinary sphincter lessen the risk of urethral atrophy? Urology. 2001 Jun; 57(6):1051-4. PMID:11377302
20. **Elliott DS**, Segura JW, Lightner D, Patterson DE, Blute ML. Is nephroureterectomy necessary in all cases of upper tract transitional cell carcinoma? Long-term results of conservative endourologic management of upper tract transitional cell carcinoma in individuals with a normal contralateral kidney. Urology. 2001 Aug; 58(2):174-8. PMID:11489692
21. Lightner DJ, **Elliott D**, Gillett M. Surgeon's corner. Transvaginal culdoplasty for posthysterectomy vaginal vault prolapse. Contemp Urol. 2003 Sep; 15(9):15-22. PMID:0
22. DiMarco DS, **Elliott DS**. Tandem cuff artificial urinary sphincter as a salvage procedure following failed primary sphincter placement for the treatment of post-prostatectomy incontinence. J Urol. 2003 Oct; 170(4 Part 1):1252-4. PMID:14501735
23. **Elliott DS**, Barrett DM. Current indications for the use of the artificial genitourinary sphincter and management of its complications. The Scientific World Journal. 2004; 4(S1):114-27.
24. Di Marco DS, Chow GK, Gettman MT, **Elliott DS**. Robotic-assisted laparoscopic sacrocolpopexy for treatment of vaginal vault prolapse. Urology. 2004 Feb; 63(2):373-6. PMID:14972496 DOI:10.1016/j.urology.2003.09.033
25. Dora CD, Dimarco DS, Zobitz ME, **Elliott DS**. Time dependent variations in biomechanical properties of cadaveric fascia, porcine dermis, porcine small intestine submucosa, polypropylene mesh and autologous fascia in the rabbit model: implications for sling surgery. J Urol. 2004 May; 171(5):1970-3. PMID:15076323 DOI:10.1097/01.ju.0000121377.61788.ad
26. **Elliott DS**, Frank I, DiMarco DS, Chow GK. Gynecologic use of robotically assisted laparoscopy: sacrocolpopexy for the treatment of high-grade vaginal vault prolapse. Am J Surg. 2004 Oct; 188(4A Suppl S):52S-56S. PMID:15476652
27. Krambeck AE, Dora CD, Sebo TJ, Rohlinger AL, DiMarco DS, **Elliott DS**. Time-dependent variations in inflammation and scar formation of six different pubovaginal sling materials in the rabbit model. Urology. 2006 May; 67(5):1105-10. PMID:16698388 PMID:0 DOI:10.1016/j.urology.2005.11.036
28. **Elliott DS**, Chow GK, Gettman M. Current status of robotics in female urology and gynecology. World J Urol. 2006 Jun; 24(2):188-92. Epub 2006 Mar 24. PMID:16557388 PMID:0 DOI:10.1007/s00345-006-0071-5
29. Petrou SP, Thiel DD, Elliot DS, Broderick GA, Wehle MJ, Young PR. Does indigo carmine prevent early artificial urinary sphincter cuff erosion? Can J Urol. 2006 Aug; 13(4):3195-8. PMID:16952328
30. **Elliott DS**, Krambeck AE, Chow GK. Long-term results of robotic assisted laparoscopic sacrocolpopexy for the treatment of high grade vaginal vault prolapse. J Urol. 2006 Aug; 176(2):655-9. PMID:0
31. Routh JC, Crimmins CR, Leibovich BC, **Elliott DS**. Impact of Parkinson's disease on continence after radical prostatectomy. Urology. 2006 Sep; 68(3):575-7. Epub 2006 Sep 18. PMID:16979722 DOI:10.1016/j.urology.2006.03.025
32. **Elliott DS**, Siddiqui SA, Chow GK. Assessment of the durability of robot-assisted laparoscopic sacrocolpopexy for treatment of vaginal vault prolapse. J Robot Surg. 2007; 1(2):163-8. Epub 2007 Jun 19. PMID:25484955 PMID:4247457 DOI:10.1007/s11701-007-0028-8

33. **Elliott DS**, Chow GK. [Management of vaginal vault prolapse repair with robotically-assisted laparoscopic sacrocolpopexy]. *Ann Urol (Paris)*. 2007 Feb; 41(1):31-6. PMID:17338498
34. Magera JS Jr, **Elliott DS**. Tandem transcorporal artificial urinary sphincter cuff salvage technique: surgical description and results. *J Urol*. 2007 Mar; 177(3):1015-9; discussion 1019-20. PMID:17296400
DOI:10.1016/j.juro.2006.10.052
35. Krambeck AE, Thompson RH, Lohse CM, Patterson DE, Segura JW, Zincke H, **Elliott DS**, Blute ML. Endoscopic management of upper tract urothelial carcinoma in patients with a history of bladder urothelial carcinoma. *J Urol*. 2007 May; 177(5):1721-6. PMID:17437796
36. Krambeck AE, Thompson RH, Lohse CM, Patterson DE, **Elliott DS**, Blute ML. Imperative indications for conservative management of upper tract transitional cell carcinoma. *J Urol*. 2007 Sep; 178(3 Pt 1):792-6; discussion 796-7 Epub 2007 Jul 16. PMID:17632132 DOI:10.1016/j.juro.2007.05.056
37. Magera JS Jr, Inman BA, **Elliott DS**. Does preoperative topical antimicrobial scrub reduce positive surgical site culture rates in men undergoing artificial urinary sphincter placement? *J Urol*. 2007 Oct; 178(4 Pt 1):1328-32; discussion 1332. Epub 2007 Aug 14. PMID:17698144 DOI:10.1016/j.juro.2007.05.146
38. **Elliott DS**, Frank I, Chow GK. Robotics and laparoscopy for vaginal prolapse and incontinence. *Current Bladder Dysfunction Reports*. 2007 Dec; 2(4):214-8.
39. Thompson RH, Krambeck AE, Lohse CM, **Elliott DS**, Patterson DE, Blute ML. Endoscopic management of upper tract transitional cell carcinoma in patients with normal contralateral kidneys. *Urology*. 2008 Apr; 71(4):713-7. Epub 2008 Feb 11. PMID:18267338 DOI:10.1016/j.urology.2007.11.018
40. Thompson RH, Krambeck AE, Lohse CM, **Elliott DS**, Patterson DE, Blute ML. Elective endoscopic management of transitional cell carcinoma first diagnosed in the upper urinary tract. *BJU Int*. 2008 Nov; 102(9):1107-10. Epub 2008 Jun 03. PMID:18522631 DOI:10.1111/j.1464-410X.2008.07766.x
41. Magera JS Jr, **Elliott DS**. Artificial urinary sphincter infection: causative organisms in a contemporary series. *J Urol*. 2008 Dec; 180(6):2475-8. Epub 2008 Oct 19. PMID:18930496 DOI:10.1016/j.juro.2008.08.021
42. Magera JS Jr, Inman BA, **Elliott DS**. Outcome analysis of urethral wall stent insertion with artificial urinary sphincter placement for severe recurrent bladder neck contracture following radical prostatectomy. *J Urol*. 2009 Mar; 181(3):1236-41. Epub 2009 Jan 18. PMID:19152938 DOI:10.1016/j.juro.2008.11.011
43. Tollefson MK, **Elliott DS**, Zincke H, Frank I. Long-term outcome of ureterosigmoidostomy: an analysis of patients with >10 years of follow-up. *BJU Int*. 2010 Mar; 105(6):860-3. Epub 2009 Aug 13. PMID:19681892
DOI:10.1111/j.1464-410X.2009.08811.x
44. Shimko MS, Umbreit EC, Chow GK, **Elliott DS**. Long-term outcomes of robotic-assisted laparoscopic sacrocolpopexy with a minimum of three years follow-up. *Journal of Robotic Surgery*. 2011; 5(3):175-80.
45. Trost L, **Elliott DS**. Male stress urinary incontinence: a review of surgical treatment options and outcomes. *Adv Urol*. 2012; 2012:287489. Epub 2012 May 8. PMID:22649446 PMCID:3356867 DOI:10.1155/2012/287489
46. Trost L, **Elliott D**. Small intestinal submucosa urethral wrap at the time of artificial urinary sphincter placement as a salvage treatment option for patients with persistent/recurrent incontinence following multiple prior sphincter failures and erosions. *Urology*. 2012 Apr; 79(4):933-8. Epub 2011 Nov 25. PMID:22119252
DOI:10.1016/j.urology.2011.09.003
47. **Elliott DS**. Con: mesh in vaginal surgery: do the risks outweigh the benefits? *Curr Opin Urol*. 2012 Jul; 22(4):276-81. PMID:22617054 DOI:10.1097/MOU.0b013e3283545991
48. Burgess KL, **Elliott DS**. Robotic/Laparoscopic prolapse repair and the role of hysteropexy: a urology

perspective. Urol Clin North Am. 2012 Aug; 39(3):349-60. PMID:22877718 DOI:10.1016/j.ucl.2012.05.006

49. Mitchell CR, Gettman M, Chow GK, **Elliott D**. Robot-assisted sacrocolpopexy: description and video. J Endourol. 2012 Dec; 26(12):1596-9. Epub 2012 Oct 09. PMID:23046290 DOI:10.1089/end.2012.0388
50. Chau VR, Maxson PM, Joswiak ME, **Elliott DS**. Male sling procedures for stress urinary incontinence. Urol Nurs. 2013 Jan-Feb; 33(1):9-14, 37; quiz 14. PMID:23556373
51. Linder BJ, **Elliott DS**. Robotic sacrocolpopexy: how does it compare with other prolapse repair techniques? Curr Urol Rep. 2013 Jun; 14(3):235-9. PMID:23296693 DOI:10.1007/s11934-012-0299-0
52. de Cogain MR, **Elliott DS**. The impact of an antibiotic coating on the artificial urinary sphincter infection rate. J Urol. 2013 Jul; 190(1):113-7. Epub 2013 Jan 09. PMID:23313209 DOI:10.1016/j.juro.2013.01.015
53. Linder BJ, Umbreit EC, Larson D, Dozois EJ, Thapa P, **Elliott DS**. Effect of prior radiotherapy and ablative therapy on surgical outcomes for the treatment of rectourethral fistulas. J Urol. 2013 Oct; 190(4):1287-91. Epub 2013 Mar 26. PMID:23538238 DOI:10.1016/j.juro.2013.03.077
54. Beddy D, Poskus T, Umbreit E, Larson DW, **Elliott DS**, Dozois EJ. Impact of radiotherapy on surgical repair and outcome in patients with rectourethral fistula. Colorectal Dis. 2013 Dec; 15(12):1515-20. PMID:23841640 DOI:10.1111/codi.12350
55. Linder BJ, de Cogain M, **Elliott DS**. Long-term device outcomes of artificial urinary sphincter reimplantation following prior explantation for erosion or infection. J Urol. 2014 Mar; 191(3):734-8. Epub 2013 Sep 7 PMID:24018241 DOI:10.1016/j.juro.2013.08.089
56. Clifton MM, Linder BJ, Lightner DJ, **Elliott DS**. Risk of repeat anti-incontinence surgery following sling release: a review of 93 cases. J Urol. 2014 Mar; 191(3):710-4. Epub 2013 Sep 20 PMID:24060639 DOI:10.1016/j.juro.2013.09.030
57. Viers BR, **Elliott DS**, Kramer SA. Simultaneous augmentation cystoplasty and cuff only artificial urinary sphincter in children and young adults with neurogenic urinary incontinence. J Urol. 2014 Apr; 191(4):1104-8. Epub 2013 Sep 20. PMID:24060640 DOI:10.1016/j.juro.2013.09.032
58. Linder BJ, **Elliott DS**. Autologous transobturator midurethral sling placement: a novel outpatient procedure for female stress urinary incontinence. Int Urogynecol J. 2014 Sep; 25(9):1277-8. Epub 2014 Mar 14 PMID:24627107 DOI:10.1007/s00192-014-2365-2
59. Linder BJ, **Elliott DS**. Autologous transobturator urethral sling placement for female stress urinary incontinence. J Urol. 2015 Mar; 193(3):991-6. Epub 2014 Oct 19. PMID:25444955 DOI:10.1016/j.juro.2014.08.125
60. Linder BJ, Chow GK, Hertzog LL, Clifton M, **Elliott DS**. Factors associated with intraoperative conversion during robotic sacrocolpopexy. Int Braz J Urol. 2015 Mar-Apr; 41(2):319-24. PMID:26005974
61. Linder BJ, Chow GK, **Elliott DS**. Long-term quality of life outcomes and retreatment rates after robotic sacrocolpopexy. Int J Urol. 2015 Aug 24. PMID:26300382 DOI:10.1111/iju.12900
62. Linder BJ, Rivera ME, Ziegelmann MJ, **Elliott DS**. Long-term Outcomes Following Artificial Urinary Sphincter Placement: An Analysis of 1082 Cases at Mayo Clinic. Urology 2015 Sep; 86 (3):602-7 Epub 2015 June 30 PMID:26135815 DOI:10.1016/j.urology.2015.05.029
63. Linder BJ, Piotrowski JT, Ziegelmann MJ, Rivera ME, Rangel LJ, **Elliott DS**. Perioperative Complications following Artificial Urinary Sphincter Placement. J Urol. 2015 Sep; 194(3):716-20. Epub 2015 Mar 14. PMID:25776908 DOI:10.1016/j.juro.2015.02.2945
64. Linder BJ, Viers BR, Ziegelmann MJ, Rivera ME, Rangel LJ, **Elliott DS**. Artificial urinary sphincter mechanical

failures: Is it better to replace the entire device or just the malfunctioning component? J Urol. 2015 Oct 19. PMID:26493494 DOI:10.1016/j.juro.2015.10.084

65. Rivera ME, Linder BJ, Ziegelmann MJ, Viers BR, Rangel LJ, **Elliott DS**. The Impact of Prior Radiation Therapy on Artificial Urinary Sphincter Device Survival. J Urol. 2015 Oct 27. PMID:26518111 DOI:10.1016/j.juro.2015.10.119
66. Ogle CA, Linder BJ, **Elliott DS**. Holmium laser excision for urinary mesh erosion: a minimally invasive treatment with favorable long-term results. Int Urogynecol J. 2015 Nov; 26(11):1645-8. Epub 2015 Jun 11. PMID:26063548 DOI:10.1007/s00192-015-2752-3

Non-Peer-reviewed Articles

1. **Elliott DS**, Cone M, Boone TB. Transabdominal sacrocolpopexy for severe vaginal vault prolapse; Indications and results. Issues in Incontinence. 2000 Apr.
2. **Elliott DS**, Barrett DM. Surgical management of the neurogenic bladder. American Urological Association Update Series. 2001 Feb.
3. Krambeck AE, **Elliott DS**. Primary realignment of the traumatic urethral distraction. American Urological Association Update Series. 2005 Oct.
4. Burgess KL, **Elliott DS**. Techniques of Abdominal Sacrocolpopexy for the Management of Apical Prolapse. American Urological Association Update Series. 2012; Lesson 11, Volume 31:109-116.
5. **Elliott DS**. Botox for overactive bladder. Mayo Clinic Health Letter. 2013 July:4.

Books

1. **Elliott DS**, Linder Brian. Urinary Dysfunction in Prostate Cancer: "Reoperative Anti-incontinence Surgery" 1 Edition. Springer; (Book)

Book Chapters

1. Barrett DM, Abol-Enein H, Castro D, Hohenfellner M, Stohrer MW, Tanagho EA, **Elliott DS**, Chancellor MB, Madersbacher H, Stein R. Surgery for neuropathic bladder. in: World Health Organization: International Consultation on Incontinence, June 1998. (Book Chapter)
2. **Elliott DS**, Barrett DM. The artificial genitourinary sphincter. In: Resnick MI, Thompson IM, editors. Advanced Therapy of Prostate Disease. Hamilton: B. C. Decker Inc.; 2000. p. 405-9. (Book Chapter)
3. **Elliott DS**, Barrett DM. Management of complications of therapy: artificial urinary sphincter. In: Resnick MI, Thompson IM. Advanced therapy of prostatic disease. London: B.C. Decker Incorp; 2000 May. (Book Chapter)
4. **Elliott DS**, Boone TB. Neuromodulation for female idiopathic detrusor instability and urge incontinence. in: Female Pelvic Reconstructive Surgery. Stanton S, Zimmern P, editors. London: Springer-Verlag Publishers, 2001. (Book Chapter)
5. **Elliott DS**. Diagnosis and management of apical prolapse. In: Goldman HB, Vasavada SP, editors. Female urology: a practical clinical guide. Totowa: Humana Press; 2007. (Current clinical urology.). p. 297-306. (Book Chapter)
6. **Elliott DS**, DiMarco DS, Chow GK. Female urologic robotic surgery: gynecologic indication for robotic-assisted laparoscopy-sacrocolpopexy for the treatment of high grade vaginal vault prolapse. In: Faust RA, editor. Robotics in surgery: history, current and future applications. New York: Nova Science Publishers; 2007. p. 137-46. (Book Chapter)

7. Elliott DS, Krambeck A, Chow GK. Robotic urogynecologic surgery. In: Patel VR, editor. Robotic urologic surgery. London: Springer; 2007. p. 194-8. (Book Chapter)
8. **Elliott DS**, Chow GK. Robotic sacral colpopexy. In: Gharagozloo F, Najam F, editors. Robotic surgery. New York: McGraw-Hill Medical; 2009. p. 347-51. (Book Chapter)
9. McGee SM, Chow GK, **Elliott DS**. Robotic sacrocolpopexy: suspension of the bladder and vagina. In: Staskin DR editor. Atlas of bladder disease. Philadelphia: Springer; 2010. p. 251-8. (Book Chapter)
10. McGee SM, Shimko MS, **Elliott DS**, Chow GK. Robot-Assisted Laparoscopic Sacrocolpopexy. In: Atlas of Robotic Urologic Surgery, Current Clinical Urology Vol. 2. 2011. p. 107-18. (Book Chapter)
11. Shimko MS, **Elliott DS**. Robotic Surgery in Urogynecology. In: Robotics in Genitourinary Surgery. Vol. 7. 2011. p. 605-10. (Book Chapter)
12. **Elliott DS**, Trost LW. Esfínter Urinario Artificial. Fellow en disfunciones miccionales y urodinamia. In: Biomaterials and Prostheses Implant in Urology. 2012. (Book Chapter)
13. Linder BJ, **Elliott DS**. Robotic Sacrocolpopexy: How Does It Compare with Other Prolapse Repair Techniques? In: Current Urology Report. New York: Springer; 2012. (Book Chapter)
14. Trost L, **Elliott DS**. Artificial Urinary Sphincter: Reoperative Techniques and Management of Complications. In: Brandes SB, Morey AF editors. Advanced Male Urethral and Genital Reconstructive Surgery. 2nd ed. New York: Springer; 2014. p. 697-709. (Book Chapter)

Editorials

1. Richelson E, **Elliott DS**. Advances in medical management of overactive bladder. Mayo Clin Proc. 2003 Jun; 78(6):681-3.
2. **Elliott DS**. Is an artificial urinary sphincter more effective than a urethral bulking agent for postprostatectomy incontinence? Nature Clinical Practice Urol. 2005 May; 2(5):220-1.
3. Chow GK, **Elliott DS**. Endoscopic cystocele surgery: lateral repair with combined suture/mesh technique. J Endourol. 2010 Oct; 24(10):1569.

Commentaries

1. **Elliott DS**, Lightner DJ, Blute ML. Medical management of overactive bladder. Mayo Clin Proc 2001 Apr; 76 (4):353-5 PMID:11322348 DOI:10.4065/76.4.353
2. **Elliott DS**, Krambeck AE, Chow GK, Lee DI. Robotics: Long-term results of robotic assisted laparoscopic sacrocolpopexy for the treatment of high grade vaginal vault prolapse - Commentary. J Endourol. 2007; 21(2):135.
3. **Elliott DS**. Can we better predict and treat urinary incontinence after prostatectomy? J Urol. 2012 Mar; 187(3):789-90. Epub 2012 Jan 15. PMID:22248524 DOI:10.1016/j.juro.2011.12.027
4. **Elliott DS**. Editorial comment. J Urol. 2013 Apr; 189(4):1442; discussion 1442-3. Epub 2013 Jan 08. PMID:23313625 DOI:10.1016/j.juro.2012.10.135
5. Linder BJ, **Elliott DS**. Reply: To PMID 22591970. Urology 2015 Sep; 86 (3):606-7 Epub 2015 Aug 07 PMID:26255584 DOI:10.1016/j.urology.2015.05.031

Audio/Video/CD-ROM/etc.

1. Frank I, **Elliott D**. SPARC Surgical Video: A New Outpatient Suburethral Sling Procedure for the Treatment of Female Stress Urinary Incontinence North Central Section of the American Urological Association (AUA). 2002 September.
2. Childs MA, McGee S, Routh J, Chow G, **Elliott DS**. Robot-Assisted Laparoscopic Sacrocolpopexy: A Review of the Learning Curve in Fifty Cases. Mayo Clinic Physician Update, News for Medical Professionals from Mayo Clinic Rochester (2009 Nov 11; Video Presentation) Epub 2009 Nov 11.
3. Trost L, **Elliott D**. SIS urethral wrap at the time of repeat AUS placement following multiple prior failed AUS and erosions. AUA. 2011 May.
4. Linder BJ, Frank I, Dozois EJ, **Elliott DS**. Robotic transvesical retourethral fistula repair after a robotic radical prostatectomy. J Endourol, Part B, Videourology. 2013 Jan; 27.
5. Trost L, **Elliott D**. Modifications to the Virtue male sling procedure: 5-points of fixation, 1-point of plication. Received first honorable mention awards. AUA in San Diego, CA. 2013 May.

Abstracts

1. **Elliott DS**, Brown JA, Barrett DM. Long term analysis of the functional durability of the AMS 800 artificial urinary sphincter: a review of 323 cases placed at the Mayo Clinic. (Abstract 1028). J Urol. 1997 Apr; 157(4 Suppl):265.
2. **Elliott DS**, Barrett DM. Long term followup and evaluation of primary realignment of posterior urethral disruption. (Abstract 855). J Urol. 1997 Apr; 157(4 Suppl):219.
3. Slezak J, Amling CL, **Elliott DS**, Blute ML, Zincke H. Should patients with very high serum PSA levels (greater-than-or-equal-to 50 ng/ml) undergo radical prostatectomy? (Abstract 1247). J Urol. 1997 Apr; 157(4 Suppl):320.
4. Blute ML, **Elliott DS**, Patterson DE, Bergstralh EJ, Segura JW. Endoscopic renal preserving surgery for management of upper urinary tract transitional cell carcinoma. (Abstract 182). Br J Urol. 1997 Sep; 80(Suppl 2):47.
5. **Elliott DS**, Barrett DM. Does the need for reoperation on an artificial genitourinary sphincter (AMS 800) place the patient at an increased risk for further reoperation due to mechanical or non-mechanical reasons. (Abstract 163). J Urol. 1998 May; 159(5 Suppl):45.
6. Frank I, **Elliott DS**, Zincke H, Blute ML. Ureterosigmoidostomy. American Urological Association Annual Meeting, Anaheim, California. 2001 Jun.
7. **Elliott DS**, Husmann DA. Recurrent urinary tract infections in patients with a hypocontractile bladder secondary to diabetes mellitus: does the addition of prophylactic antibiotics to cic alter the incidence of bacteriuria and symptomatic uti's? J Urol. 2002 Apr; 167(4):8.
8. Kausik S, **Elliott DS**. External beam radiation and its effect on artificial urinary sphincter long-term function. American Urological Association Annual Meeting, Orlando, Florida. 2002 Jun.
9. DiMarco D, **Elliott DS**. Long term results of tandem urethral cuff for the treatment of male incontinence following RRP. North Central Section, American Urological Association, Chicago, Illinois. 2002 Oct.
10. Dora C, **Elliott DS**. Preliminary results of SPARC suburethral sling. North Central Section, American Urological Association, Chicago, Illinois. 2002 Oct.
11. Dimarco DS, Chow GK, Gettman MT, **Elliott DS**. Robotic-assisted laparoscopic sarcocolpopexy (Abstract MP 18/17). J Endourol. 2004 Nov; 18(Suppl 1):A109.

12. Hawatmeh SI, **Elliott DS**. OB tape suburethral sling for stress urinary incontinence (Abstract V496). J Urol. 2005 Apr; 173(4):135.
13. Krambeck AE, Dora CD, DiMarco DS, Sebo TJ, Zobitz ME, **Elliott DS**. Time dependent variations in inflammatory reaction and scar formation of cadaveric fascia, porcine dermis, porcine small intestine submucosa, polypropylene mesh and utologous fascia in the rabbit model: implications for pubovaginal sling surgery (Abstract 931). J Urol. 2005 Apr; 173(4):252.
14. Webster W, **Elliott D**. Age and obesity predict early failure of synthetic suburethral slings for stress urinary incontinence. International Continence Society Meeting, Montreal, Canada. 2005 Aug.
15. Magera JS Jr, **Elliott DS**. Advancement in salvage procedure following failed artificial urinary sphincter: tandem transcorporal artificial urinary sphincter cuff technique (Abstract V1675). J Urol. 2006 Apr; 175(4 Suppl):540.
16. Krambeck AE, Thompson RH, Segura JW, Patterson DE, Zincke H, Blute ML, **Elliott DS**. Endoscopic management of upper tract urothelial carcinoma in patient with a history of primary bladder urothelial carcinoma (Abstract 1100). J Urol. 2006 Apr; 175(4 Suppl):354.
17. Thompson RH, Krambeck AE, Patterson DE, Segura JW, Blute ML, **Elliott DS**. Endoscopic treatment of upper tract urothelial carcinoma in patients with solitary kidneys (Abstract 47). J Urol. 2006 Apr; 175(4 Suppl):16-7.
18. Routh JC, Leibovich BC, Crimmins CR, **Elliott DS**. Parkinson's disease impact on voiding function after radical prostatectomy (Abstract 1603). J Urol. 2006 Apr; 175(4 Suppl):516-7.
19. Krambeck AE, Thompson RH, Patterson DE, Segura JW, Blute ML, **Elliott DS**. Conservative management of upper tract urothelial carcinoma in patients with imperative indications (Abstract VP6-01). J Endourol. 2006 Aug; 20(Suppl 1):A32.
20. Krambeck AE, Thompson RH, Patterson DE, Segura JW, Blute ML, **Elliott DS**. Endoscopic management of upper tract urothelial carcinoma in patients with a history of primary bladder urothelial carcinoma (Abstract VP6-02). J Endourol. 2006 Aug; 20(Suppl 1):A32.
21. Thompson RH, Krambeck AE, Patterson DE, Blute ML, Segura JW, **Elliott DS**. Endoscopic treatment of upper tract urothelial carcinoma in patients with normal contraateral kidneys (Abstract VP4-02). J Endourol. 2006 Aug; 20(Suppl 1):A20.
22. Childs MA, Routh JC, Chow GK, **Elliott DS**. Robotic sacrocolpopexy: the learning curve for a novel surgical technique. J Endourol. 2010 Sep; 24(Suppl 1):A205-6.
23. **Elliott DS**. Impact of Radiotherapy on Surgical Repair and Outcomes in Patients with Rectourethral Fistula. 67th Annual Meeting of the Canadian Urological Association. 2012 June.
24. **Elliott DS**, Chow GC. Comparative surgical complications of the robotic sacrocolpopexy for pelvic organ prolapse vs. traditional transabdominal sacrocolpopexy. BJU Int. 2012 Oct; 110:57-8.
25. Linder B, Umbreit E, Larson D, Dozois E, **Elliott D**. The impact of prior radiotherapy on outcomes following surgical repair of a rectourethral fistula in men with prostate cancer. Neurourol Urodyn. 2013 Feb; 32(2):174.
26. Linder B, **Elliott D**. Long-term outcomes for artificial urinary sphincter reimplantation following prior device explantation for erosion or infection. Neurourol Urodyn. 2014 Feb; 33(2):170.
27. Linder B, Piotrowski J, Zieglemann M, Miest T, Rivera M, Ogle C, **Elliott D**. A prospective evaluation of complications after artificial urinary sphincter placement and their impact on device survival. Neurourol Urodyn. 2015 Feb; 34:S26.

28. Linder B, **Elliott D**. Autologous transobturator urethral sling placement for female stress urinary incontinence. *Neurourol Urodyn*. 2015 Feb; 34:S50.
29. Rivera M, Ziegelmann M, Linder B, Viers B, Rangel L, **Elliott D**. Effects of radiation therapy on device survival among individuals with artificial urinary sphincters. *Neurourol Urodyn*. 2015 Feb; 34:S80-1.
30. Ogle C, Linder B, **Elliott D**. Holmium laser excision of genitourinary mesh exposure following anti-incontinence surgery: minimum 6 month follow-up. *Neurourol Urodyn*. 2015 Feb; 34:S26.
31. Ziegelmann M, Linder B, Rivera M, Ogle C, **Elliott D**. Outcomes for artificial urinary sphincter placement after prior male urethral sling failure. *Neurourol Urodyn*. 2015 Feb; 34:S26-7.
32. Linder B, **Elliott D**. Urethral management during artificial urinary sphincter explantation for erosion. *Neurourol Urodyn*. 2015 Feb; 34:S55-6.

* Indicates that the primary author was a mentee of this author.